








GUIDELINES

EuroGuiderm guideline on lichen sclerosus—introduction into lichen sclerosus

G. Kirtschig¹  | M. Kinberger²  | A. Kreuter³ | R. Simpson⁴ | A. Günthert⁵ | C. van Hees⁶ | K. Becker⁷ | M. J. Ramakers⁸ | M. Corazza⁹ | S. Müller¹⁰ | S. von Seitzberg¹¹ | M. J. Boffa¹² | R. Stein¹³ | G. Barbagli¹⁴ | C. C. Chi^{15,16}  | J. N. Dauendorffer¹⁷  | B. Fischer¹⁸ | M. Gaskins² | E. Hiltunen-Back¹⁹ | A. Höfner¹⁸ | N. H. Köllmann¹⁸ | H. Kühn²⁰ | H. K. Larsen²¹ | M. Lazzeri²² | W. Mendling²³ | A. F. Nikkels²⁴ | M. Promm²⁵ | K. K. Rall²⁶ | S. Regauer²⁷ | M. Sárdy²⁸  | N. Sepp²⁹ | T. Thune³⁰ | A. Tsiogka³¹  | S. Vassileva³² | L. Voswinkel²⁰ | L. Wölber³³ | R. N. Werner² 

Correspondence

Gudula Kirtschig, Medbase Health Centre, Unterer Graben 1, Frauenfeld CH-8500, Switzerland.
 Email: g.kirtschig@gmail.com

Funding information

EuroGuiDerm Centre for Guideline Development

Abstract

Introduction: Lichen sclerosus (LS) is an inflammatory skin disease affecting all ages. LS typically involves the anogenital site where it causes itching and soreness. It may lead to sexual and urinary dysfunction in females and males; however, it may be asymptomatic. First signs of LS are redness and oedema, typically followed by whitening of the genital skin; sometimes fissuring, scarring, shrinkage and fusion of structures may follow in its course. LS is associated with an increased risk of genital cancer. LS has a huge impact on the quality of life of affected patients, and it is important to raise more awareness of this not uncommon disease in order to diagnose and treat it early.

Objectives: The guideline intends to provide guidance on the diagnostic of LS, highlight important aspects in the care of LS patients (part 1), generate recommendations and treatment algorithms (part 2) on topical, interventional and surgical therapy, based on the latest evidence, provide guidance in the management of LS patients during pregnancy, provide guidance for the follow-up of patients with LS and inform about new developments and potential research aspects.

Materials and Methods: The guideline was developed in accordance with the EuroGuiDerm Methods Manual v1.3 <https://www.edf.one/de/home/Guidelines/EDF-EuroGuiDerm.html>. The wording of the recommendations was standardized (as suggested by the GRADE Working Group). The guideline development group is comprised of 34 experts from 16 countries, including 5 patient representatives.

Results: Ultrapotent or potent topical corticosteroids in females and males, adults and children remain gold standard of care for genital LS; co-treatment with emollients is recommended. If standard treatment fails in males, a surgical intervention is recommended, complete circumcision may cure LS in males. UV light treatment is recommended for extragenital LS; however, there is limited scientific evidence. Topical calcineurin inhibitors are second line treatment. Laser treatment, using various wave lengths, is under investigation, and it can currently not be recommended for the treatment of LS. Treatment with biologics is only reported in single cases.

For affiliations refer to page 18.

© 2024 European Academy of Dermatology and Venereology.

Conclusions: LS has to be diagnosed and treated as early as possible in order to minimize sequelae like scarring and cancer development. Topical potent and ultrapotent corticosteroids are the gold standard of care; genital LS is often a lifelong disease and needs to be treated long-term.

The recommendations are presented throughout this guideline as displayed below: alongside the wording of the recommendations, the arrow(s) and colours indicate the direction and the strength of each recommendation. The rate of agreement (consensus strength) is also displayed as the actual percentage and in form of a category-type pie-chart.

The wording of the recommendations was standardized, [Table 1](#) (as suggested by the GRADE Working Group).¹

Some sections of the guideline were adopted from the previous version² of the guideline without changes.

INTRODUCTION

Definition of disease

Lichen sclerosis (LS) is an inflammatory skin disease that typically involves the anogenital site where it causes itching and soreness; it may lead to sexual and urinary dysfunction in women and men; however, it may be asymptomatic. First signs of LS are usually a whitening of the genital skin; sometimes, redness and oedema, fissuring, scarring, shrinkage and fusion of structures may follow in its course; it is associated with an increased risk of genital cancer. Extragenital disease occurs in a minority of patients. The course of LS is usually chronic. Treatment remains unsatisfactory, particularly in women as disabling scar formation is common despite treatment.³⁻⁶ There is some evidence that LS in males may go into remission after circumcision; however, good studies are lacking.

Synonyms like kraurosis vulvae, balanitis xerotica obliterans and white spot disease are old terms and should no longer be used. The suffix ‘et atrophicus’ has been dropped because it is recognized that some cases of LS are associated with a hypertrophic, rather than atrophic, epithelium.

LS has a huge impact on the quality of life of affected patients, and it is important to raise more awareness of this not

uncommon disease in order to diagnose and treat it early.⁷⁻⁹ This guideline aims to highlight potential triggers for LS, offer advice on current treatment options and suggest future research strategies.

Histopathology

A biopsy to confirm the clinical diagnosis is not considered necessary in all instances, particularly if the clinical picture is diagnostic; however, a biopsy at baseline may be helpful.

A biopsy is certainly indicated if there is doubt about the clinical diagnosis, if there is no response to treatment or if a malignancy or pre-malignancy is suspected. In children, a vulval or penile biopsy is not usually performed, because it may be very traumatic for the child and there is no risk of dysplasia or cancer in prepubertal children. It should be reserved for cases with an uncertain diagnosis and for those who fail to respond to treatments.¹⁰ Biopsies in the genital area in particular in children should be performed by a physician with expertise.

A biopsy should be taken from a typical lesion; this is usually an area of whitish appearance (hyperkeratosis, ‘pallor’ or sclerosis). If this cannot be found, for example, if fissures or erosions are the complaint, a biopsy may be taken at the end of a fissure, often appearing in the interlabial sulcus, or at the edge of an erosion (not from the middle of an erosive lesions), or, for example, at the posterior end of the labia minora if they appear shortened which indicates disease activity.

If no baseline biopsy was taken before treatment, a 3-week pause of treatment is requested for a reliable histological diagnosis. If this cannot be tolerated by the patient, it is essential to inform the pathologist about the type of treatment. Depending on the length and type of treatment, histological features may be altered.

TABLE 1 Wording of recommendations.

Strength	Wording	Symbols	Implications
Strong recommendation for the use of an intervention	‘We recommend . . .’	↑↑	We believe that all or almost all informed people would make that choice.
Weak recommendation for the use of an intervention	‘We suggest . . .’	↑	We believe that most informed people would make that choice, but a substantial number would not.
No recommendation with respect to an intervention	‘We cannot make a recommendation with respect to . . .’	0	At the moment, a recommendation in favour or against an intervention cannot be made due to certain reasons (e.g. no reliable evidence data available, conflicting data or conflicting outcomes, etc.)
Weak recommendation against the use of an intervention	‘We suggest against . . .’	↓	We believe that most informed people would make a choice against that intervention, but a substantial number would not.
Strong recommendation against the use of an intervention	‘We recommend against . . .’	↓↓	We believe that all or almost all informed people would make a choice against that intervention.

Typical histological features of an established LS lesion are (Figure 1)

- compact orthohyperkeratosis,
- epidermal atrophy,
- basal cell degeneration,
- dermal hyalinization,
- an interphase dermatitis with a band-like lymphocytic infiltrate, typically underneath the hyalinized, oedematous dermis¹¹ and
- follicular plugging in hair bearing skin.

Corticosteroid treatment may induce a remission of the hyperkeratosis and a previously existing mild subepithelial sclerosis. It will especially lead to a reduction of the lymphocytic infiltrate, and will therefore alter all features that result from inflammation such as an interphase dermatitis, basement membrane destruction and keratinocyte damage. Anti-fungal treatment, which is often administered in

patients with LS because of a mistakenly diagnosed candida infection, may induce a hypersensitivity reaction leading to a psoriasiform reaction pattern of the skin. In such situations, also eczema/dermatitis (atopic or seborrheic), in particular if early LS is suspected, must be considered.

Genital LS is sometimes difficult to distinguish from genital mucosal/erosive lichen planus (LP). However, LP has several pathognomonic clinical and histological features that usually allow a distinction from LS:

- involvement of glycogenated mucosal tissue (oral, oesophageal, vaginal, vestibular vulval mucosa),
- the histological correlate of Wickham striae, pathognomonic for LP, is a focal and circumscribed accentuation of the granular cell layer, often referred to as wedge-shaped hypergranulosis and focal compact hyperkeratosis,
- keratinocyte apoptosis, not seen in LS,
- circumscript, scarring alopecia in scalp involvement,
- typical nail changes (Kirtschig, *Gynecologic Dermatology*).¹²

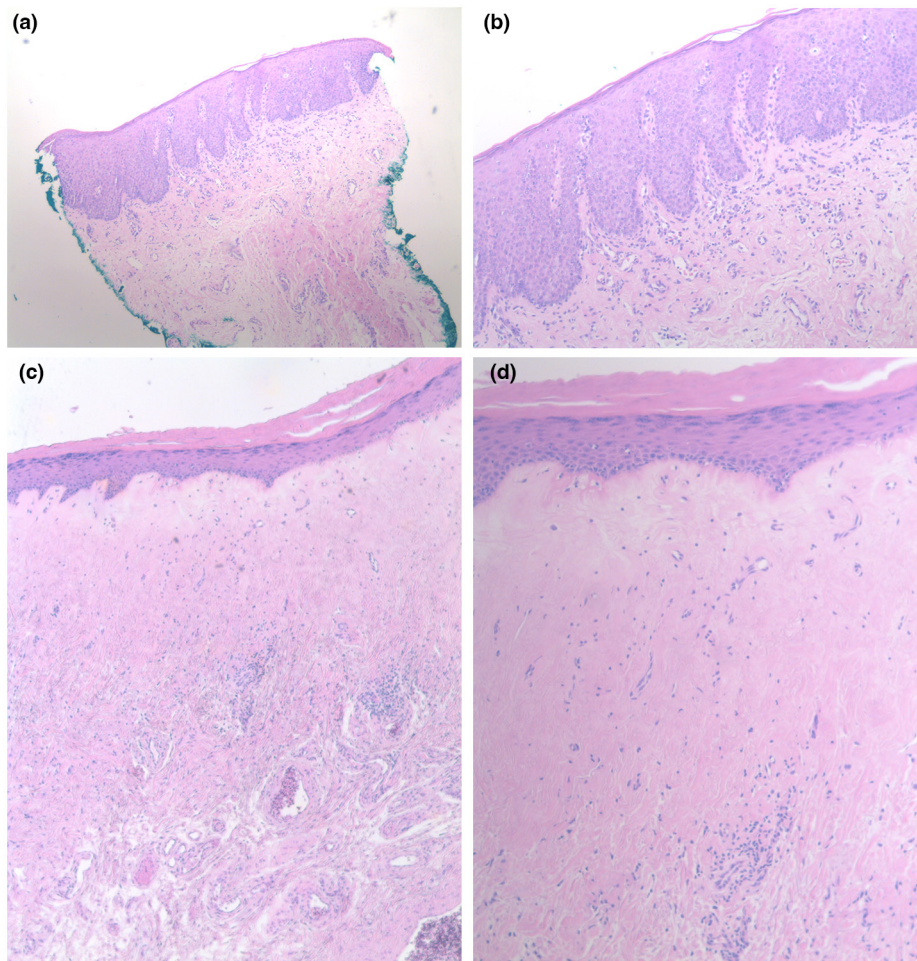

FIGURE 1 Histopathology of early LS in (a, b) (see corresponding clinical Figure 2c), the biopsy was taken from the right interlabial sulcus). Epidermal acanthosis with some hyperkeratosis, rete ridges are broadened. The upper dermis contains a lichenoid lymphocytic infiltrate and is a bit oedematous. Blood vessels are slightly dilated in the upper plexus. Late LS in (c, d) shows an atrophic epidermis, with orthohyperkeratosis, rete ridges are partly elapsd, and there is a broad subepidermal oedema and swollen and homogenized collagen fibres. Blood and lymphocytic vessels are dilated. The lichenoid lymphocytic infiltrate is pushed by the oedema to middermis. We thank Luis Mario Orantes-Aguirre, Unilabs Bern, Switzerland, for the provision of the histological pictures.

Twenty-five years ago, Fung & LeBoit already made an attempt to establish the histological differences between LS and LP, and consensus is still not achieved (Table 2).

Day et al.¹⁴ suggest the following clinicopathologic diagnosis of genital mucosal/erosive LP incorporating 5 criteria: (a) a well-demarcated, glazed red macule or patch at labia minora, vestibule and/or vagina, (b) disease affects hairless skin, mucocutaneous junction and/or non-keratinized squamous epithelium, (c) evidence of basal layer damage, categorized as degenerative or regenerative, (d) a closely applied band-like lymphocytic infiltrate and (e) absent subepithelial sclerosis.

However, it has to be noticed that there is a spectrum of histological and clinical features in LS and in early disease some features seen in established disease are missing. In early LS (Figures 1a,b and 2c), some classical features like the hyalinization of the upper dermis may be lacking and a firm histological diagnosis cannot be made. Attili & Attili made an attempt to establish the various features of early and late

TABLE 2 Summary of histological differences between LS and LP established by Fung & LeBoit in 1998¹³.

	LS % with stated feature	LP % with stated feature
Psoriasiform lichenoid pattern	100	0
Basilar epidermotropism	78	0
Loss of papillary dermal elastic fibres	100	33
Basement membrane thickening	44	0
Epidermal atrophy	33	0
Many cytoid bodies	0	100
Wedge-shaped hypergranulosis	11	100
Basal squamatization	25	100
Pointed rete ridges	11	83

LS (Table 3).¹⁵ However, this needs to be confirmed and consented. In any case, histological and clinical features have to be correlated, and sometimes, only time will show how the disease will develop before a firm diagnosis can be made.

Also, hypertrophic forms of genital LS and LP may show similar clinical and histological features making a distinction difficult in some cases. Of particular importance is to rule out precancerous or cancerous lesions. Squamous cell cancers (SCC) in LS develop independent of human papilloma virus (HPV) infection. While HPV induced SCC develop slowly over several years, HPV-independent SCC can develop rapidly within several months.¹⁷ Therefore, any new hyperkeratotic lesion or newly arising erosions and ulcerations are suspicious for a HPV-independent vulval intraepithelial neoplasia, also referred to as differentiated vulval intraepithelial neoplasia and should be biopsied.

In conclusion, greater awareness of the clinicopathological spectrum of LS should enable early diagnosis and treatment. A biopsy read by an experienced (dermato)histopathologist is particularly helpful to rule out clinical differential diagnoses such as LP and eczema, atopic or seborrheic, in particular if early LS is suspected, and detect precancerous and cancerous lesions.

Genetic predisposition

A genetic predisposition is implicated. A positive family history of LS is observed between 5.4% and 12% of patients with genital LS in British, Italian and Dutch studies.¹⁸⁻²² Familial occurrence is probably higher than expected and may be as high as 39%.^{19,23}

HLA Immunogenetic studies have demonstrated a significant association with particular HLA class II antigens in patients compared with controls.²⁴⁻²⁷ The existence of a susceptibility gene for sclerosis in this region of the MHC is

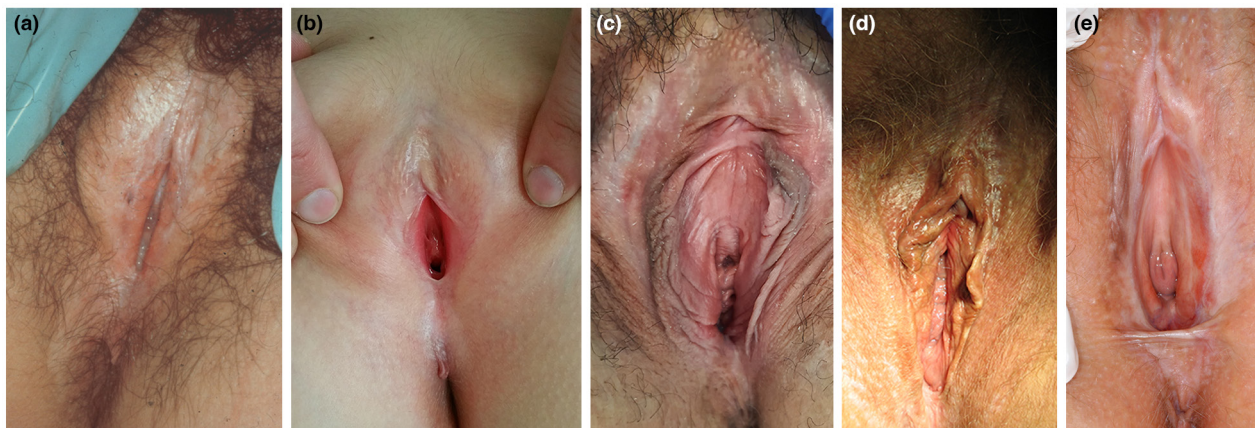

FIGURE 2 (a–e) Lichen sclerosus in two (pre-)pubertal girls showing severe hyperkeratosis around the clitoris and interlabial sulci in (a)¹⁶ and mild hyperkeratosis around the clitoris and posterior fourchette in (b). (c) shows early LS without any sclerotic changes but complaint of itch, fissuring during intercourse and a short left labium minus (corresponding histology see Figure 1a,b). (d) shows white lesions in around the clitoris and possibly posterior fourchette in a woman with LS; and severe hyperkeratosis, fusion above the clitoris resulting in a buried clitoris and regressed/absorbed labia minora resulting in severe architectural changes and an ecchymosis at the left interlabial sulcus, typically seen in LS in (e).

TABLE 3 Histological stages of genital lichen sclerosis (133 cases).¹⁵

	Early pre-sclerotic phase		Sclerotic phase conventional lichen sclerosis		Atrophic phase
	Stage 1a (17%)	Stage 1b (27%)	Stage 2a (44%)	Stage 2b (4%)	Stage 3 (8%)
Epidermis	Psoriasiform	Widening of papillae and loss of rete ridge pattern	Thin and flat epidermis	Pseudo-epithelial hyperplasia	Thin and atrophic
Basement zone	Vacuolar/lichenoid interface dermatitis with an indistinct basement membrane	Diffuse dermal lymphocytic infiltrate with thickened or multi stranded basement membrane	Thickened basement membrane merging with hyalinized papillary dermis. Focal basilar lymphocytic infiltration	Diffuse vacuolar change with basilar infiltration of lymphocytes	Thin basement membrane. No inflammatory cells
Papillary dermis	Normal	Patchy peri vascular lymphocytic infiltrates. New capillaries with thicker walls	Loss of normal structure with hyalinization and sclerosis	Loss of normal structure with hyalinization and sclerosis	Normal structure replaced by loose matrix of fibrosis. Negligible inflammatory cells
Reticular dermis	Normal	Normal	Mid-dermal band of lymphocytic infiltrate along with thick walled and dilated blood vessels	Structural loss with hyalinization and sclerosis	Loose matrix of fibrosis. Negligible inflammatory cells

underlined by the finding that the same region is associated with an increased risk of autoimmune diseases in women.²⁸

LS is described to occur in individuals with Turner syndrome (X0 chromosome) and with a Fitzpatrick phototypes 1 and 2 in boys.²⁹ The association of Turner syndrome and LS leads to speculations of the influence of low oestrogen; Turner syndrome is also associated with an increased risk of immune mediated inflammatory disease, such as autoimmune thyroiditis, coeliac disease, type 1 diabetes mellitus, inflammatory bowel disease, alopecia areata or vitiligo. The presence of isochromosome iXq and exposure to oestradiol may contribute to the development of the autoimmune process.³⁰⁻³²

Gene expression pattern of LS in males using DNA microarray functional analysis revealed increased expression in adults and children in the immune response/cellular defence gene ontology (GO) category and reduced expression in other categories including genes related to squamous cancer. No specific HPV, autoimmune or squamous carcinogenesis-associated gene expression patterns were found. ECM1 and CABLES1 expression were significantly reduced in paediatric and adult samples, respectively; the meaning of this needs further evaluation.³³

In contrast, the median mRNA as well as mean protein expression of ECM proteins (e.g., proteoglycans, ECM-1) and connective tissue growth factor (CTGF) was found to be higher in vulval LS in the study by Gambichler et al.³⁴ TGF- β /Smad-3 independent up-regulation of CTGF may induce accumulation of ECM proteins and maintain fibrosis in chronic vulval LS.

Epigenetics refers to functionally relevant changes in the genome other than those of DNA sequence that can lead to changes in gene expression or cellular phenotype. Vulval LS is associated with altered expression of IDH enzymes and

aberrant hydroxymethylation indicating an epigenetic background for the pathogenesis of vulval LS.³⁵ Hypermethylation of the promoters of genes like IRF6 and RAR β , with their subsequent down-expression, seems to play a role in vulval LS progression towards cancer.^{36,37} The involvement of an aberrant methylation of the promoters of these and other genes in the pathogenesis of vulval LS is less evident.

Immunological findings

T cells: Terlouw et al. describe an autoimmune phenotype in vulval LS, characterized by increased levels of Th1-specific cytokines, a dense T-cell infiltrate and enhanced BIC/miR-155 expression, a microRNA involved in regulation of the immune response.³⁸

Pilatcz et al. investigated the cellular composition, inflammatory infiltrate and microenvironment in boys with congenital phimosis and LS. They found distinct expression patterns of tissue remodelling associated genes characterized by over expression of bone morphogenetic protein 2 and its corresponding receptor, matrix metalloproteinases 1 and 9 and tissue inhibitor of metalloproteinases 1, cytokine chemokine ligands 5 (RANTES) and interleukin 4, and TGF- β 2 and its corresponding receptor.³⁹

Kaya et al. described that CD44-targeted deficiency in mouse epidermis results in a LS-like histological picture.⁴⁰ In human genital and extragenital LS lesions, the epidermal expression of CD44 is decreased or absent, both at the protein and mRNA levels, which is correlated with an accumulation of hyaluronate in the superficial dermis. This suggests that LS might result from an epidermal damage of unknown origin, responsible for a progressive decrease in keratinocyte CD44, subsequently leading to dermal changes

in which hyaluronate accumulation is a conspicuous feature.⁴¹ However, increased epidermal and dermal staining in areas where there was a band of inflammatory cells but decreased in areas of sclerotic skin using a pan CD44 marker was observed by Farrell et al.⁴²

Tchorzewski et al. describe that the involution of lichen sclerosis-affected tissues may be the suppressive effect exerted by CD4+CD25+ suppressor T lymphocytes, the increase in IL-10 inhibitory cytokine production, and diminished granulocyte ROI production. Inflammatory infiltrates in the affected regions of the skin are characterized by a diminished number of CD3 lymphocytes bearing the CD26 molecule, which may be responsible for an autocrine defect in bioactive mediator degradation.⁴³

The dysregulation of certain mediators, like Dkk-1, GDF-15 IGFBP-2 and CHI3L1, involved in both inflammatory processes and collagen metabolism in keratinocytes and fibroblasts obtained from vulval LS samples have been identified by Corazza et al. Both keratinocytes and fibroblasts seem to actively participate in this process, with peculiar and in some way different profiles of mediators' release.^{44,45}

Humoral autoimmunity

An increased incidence of autoantibodies to the extracellular matrix protein 1 (ECM1) and autoantibodies to BP180 antigen in LS are reported. This may support the idea of LS being a (humoral) autoimmune disease;⁴⁶⁻⁴⁹ however, it may be a secondary phenomenon.

Interestingly, the clinicopathological phenotype of lipid proteinosis, which results from mutations in ECM1, resembles LS.⁴⁶ However, the pathogenic relevance of these findings needs further investigation.

A significant interferon-gamma production was observed in response to the NC16A peptides in 6 of the 14 vulval LS patients, but not in the control subjects. There was an associated autoantibody response to BP180 in 3 LS patients with T-cell responses. These data suggest that in some vulval LS patients, NC16A domain-specific T cells circulate at sufficiently high frequency to be detectable in vitro and show rapid effector function.⁵⁰

However, no increased percentage of anti-BP180 autoantibodies in LS were detected in a cohort from Greece. Authors suggest that autoantibodies in patients with genital LS represent rather an epiphenomenon than a true component of LS pathogenesis.⁵¹

Oxidative stress, which is involved in the pathogenesis of several autoimmune and malignant disorders, may contribute to these processes in LS.⁵² Increase of lipid peroxidation products was found within the basal cell layers of the epidermis of LS, thus co-localizing with ECM1. Oxidative DNA damage was detected throughout LS biopsies indicating that oxidative damage to lipids, DNA and proteins may contribute to sclerosis, autoimmunity and carcinogenesis in LS. The possible role of TP53 mutations in the development of vulval cancer in LS is postulated.

Associated diseases

Immune mediated inflammatory diseases like thyroid disease (most common), vitiligo, alopecia areata, autoimmune bowel disease, rheumatoid arthritis, primary biliary cirrhosis, pernicious anaemia, localized scleroderma/morphoea, systemic lupus erythematosus, frontal fibrosing alopecia⁵³ and multiple sclerosis are more frequently described in genital LS patients. These associations are more common in females (19% to 54%) than in males (3% to 5%).^{24,26,54,55,56,57,58,59,60,61,62,63,64}

The prevalence of psoriasis (Th1 response) in vulval LS patients was found to be higher than in the general population and among non-LS patients.^{65,66}

Atopic dermatitis (Th2 response) was found more commonly in boys with LS compared to circumcised boys without LS.^{67,68} In male patients, LS is associated with an increased body mass index and has been associated with coronary artery disease, diabetes mellitus and tobacco use.^{69,70}

Diabetes mellitus (DM) and LS are more frequently reported than expected, some recommend DM screening in LS.^{21,71}

Women with LS may have other bladder, bowel and pain comorbidities. In a series of 308 women with LS seen at a vulval clinic, self-reported conditions were overactive bladder (15.3%), stress urinary incontinence (27.9%), constipation (32.5%), irritable bowel syndrome (19.5%), thyroid dysfunction (33.1%) (2 to 3-fold increased risk),⁷² fibromyalgia (9.1%), temporomandibular joint disorder (13.0%) and vulval pain (83.1%).⁷³ A multicentre Italian study evidenced that metabolic factors (obesity, hypertension, hypothyroidism and a sedentary lifestyle) may play a role in genital LS pathogenesis in genetically predisposed patients, and that risk profile is similar in males and females.^{22,70}

Hu et al. compared the demographics and self-reported medical comorbidities of patients with vulval LS ($n=865$) with those of women with other vulval conditions ($n=1118$). Increasing age, thyroid disease and anorectal fissures were significantly associated with vulval LS. The association between anorectal fissures and vulval LS likely represents a sequela of the disease rather than a true comorbidity.⁶²

The association of genital melanoma and LS is described in several case series, mainly in women.⁷⁴ Vulval melanoma is rare, with an incidence of 0.10–0.13 per 100,000 individuals, presenting typically in postmenopausal women. There seems to be an increased incidence of vulval melanoma among patients with LS, also in girls!⁷⁵ The increased risk of vulval melanoma and SCC should be noted in patients with LS.

EPIDEMIOLOGY

Incidence/prevalence

The exact prevalence of LS is unknown and is probably underestimated, possibly because LS is underdiagnosed.^{76,77} It is a disease commonly seen in 'vulval' and 'penile' clinics. Together with psoriatic dermatitis and other lichenoid

interface dermatoses, it counts for the majority of specimens in pathology departments investigating foreskins.⁷⁸

The suspected prevalence varies between 0.1% and 3% for children and old women (>80 years), respectively.^{76,79,80,81} Extrapolation from the Oxford clinic data suggests that approximately 150–200 women per million population present each year.⁸² A recent study determined an incidence of LS in women by age 80 of 1.6%.⁸³ The incidence in males was estimated to be 0.07% according to retrospectively reviewed discharge records at an US Army Medical Centre.⁸⁴

Age at onset

LS can occur at any age. The prevalence of vulval LS increases with age, women after the menopause are most commonly affected, which may not necessarily be linked to the post-menopausal status.^{21,81} However, in about 20% of the women the onset of disease is premenopausal.⁸⁵ A second peak is thought to occur before puberty⁸⁶; both peaks are in the non-reproductive years and are associated with low oestrogen levels. It could be that a low oestrogen level has an aetiological role which may be linked to the differences in immune responses (oestrogen favours T-cell mediated rather than antibody responses). Alternatively, the age distribution could be related to less lubrication allowing mechanical trauma (Koebner phenomenon). However, Wallace described a continuous increase in incidence from puberty to perimenopause peaking around the menopause with decrease thereafter. In men, the incidence seems to increase after puberty, with possibly a prepubertal peak, and decreases again in older age (>60 years).^{81,84,87,88,89} The incidence almost doubled in the third decade in one study; this may, however, be attributed to the study setting being performed at a Military Medical Centre⁸⁴ but a peak around the third decade is also observed in a non-military setting.⁸⁷

Sex ratio

Women seem more often affected than men, with a reported female:male ratio between 3:1 and 10:1; however, an equal gender distribution was observed in a Greek general hospital.^{60,80,81,89,90,91,92,93,94}

CLINICAL PRESENTATION AND SEQUELAE OF DISEASE

LS is a chronic disease with waxing and waning symptoms. Itch or pain is the main initial complaint in genital LS in women and sexual and urinary dysfunction in men.⁹⁵

Females

The characteristic sites involved in females are the interlabial sulci, labia minora, clitoral hood, the posterior fourchette,

perineal body and perianal skin (often in girls) (Figure 3). Labia majora and the urethral meatus may be affected in rare cases.

Males

LS in men and boys usually occurs on the glans penis, coronary sulcus, urethral meatus and/or foreskin, with a predilection for the perifrenular area (Figure 4), and may cause phimosis in a previously retractable foreskin or adhesions of the foreskin to the glans causing dysuria or painful erection. Acquired (secondary) phimosis in males is highly suspicious to be caused by LS. Rarely, the penile shaft, perineal, scrotal and perianal skin are affected. Meatal stenosis may lead to problems passing urine and urinary obstruction; urethral disease can be a severe complication. LS in men is thought to more frequently affect uncircumcised or late circumcised men and occurs only rarely in those who were circumcised shortly after birth.^{87,96}

Extragenital LS

LS of the extragenital skin alone is rare and has been reported in about 6% of all affected women.⁸¹ Involvement of the scalp, including bullous variants and scarring alopecia, is rare but reported.^{97–99} It is generally taught that LS does not affect the oral mucosa, nails or vagina; however, the occurrence at these sites is reported.^{90,100,101,102,103,104}

Symptoms of LS

Women and girls commonly report itching, burning pain and anal or genital bleeding due to fissuring of the affected tissue. Women also report painful, less pleasurable or even impossible sexual intercourse due to stenosis and scarring. Painful defecation may be a problem (because of fissures), especially in girls, causing constipation. Soft stools after a fibre rich diet may help. Children may also present with gastrointestinal complaints, besides constipation, regulation of the nutrition and defecation may help.

Signs of LS

The primary lesions on the skin are flat ivory-coloured spots (Figures 2c and 5), which may merge together into crinkly thin (skin atrophy) or hyperkeratotic patches (Figures 5 and 6b). On the vulva or penis, there may be oedema, an erythema adjacent to hypopigmented spots (either hyperkeratotic; Figure 6b or sclerotic) and fissures. Purpura or ecchymoses are typical and harmless but for some patients distressing features of LS. Scarring is common and is observed in about 80% of women and 30% of girls with LS.⁵ It may lead to loss and agglutination of the labia minora, possibly midline fusion with fusion of the clitoral hood burying the clitoris and narrowing and rarely obliteration of the vaginal introitus. Perianal

involvement is typical in females, rarely seen in males, showing erythema, skin atrophy or sclerosis with erosions and fissures, or rarely scarring possibly leading to anal stenosis.

The Koebner phenomenon that describes the development of lesions in previously normal looking skin after scratching or other trauma is well recognized.⁸¹

Symptoms

- Itch (mainly in genital LS in females)
- Pain/Soreness
- Burning
- Irritation
- Feeling of dryness
- Dysaesthesia
- Constipation, in perianal involvement, particularly in girls
- Dyspareunia or apareunia (disturbed sexual functioning)
- Dysuria (pain, disturbed urinary stream)
- Urinary bladder pain (abacterial cystitis)
- LS can be asymptomatic

Signs

- Oedema (swelling of the skin)
- Slight erythema (redness)
- Hyperkeratosis (white thickened skin; hyperkeratosis on histology)
- Sclerosis (tight, yellowish white skin, for example, resulting in phimosis; dermal hyalinization on histology)
- Pallor (pale, whitish areas; the histological correlate is not described)
- Atrophic skin (crinkly skin; epidermal atrophy on histology)
- Fissuring (skin fragility, loss of elasticity leading to splitting of skin)
- Erosions
- Blistering is very rare
- Ecchymoses/purpura is common in genital LS (due to fragile, sclerotic and ectatic blood vessels)
- Changes may be localized to the vulva or include the perianal area, forming a 'figure-of-eight' distribution

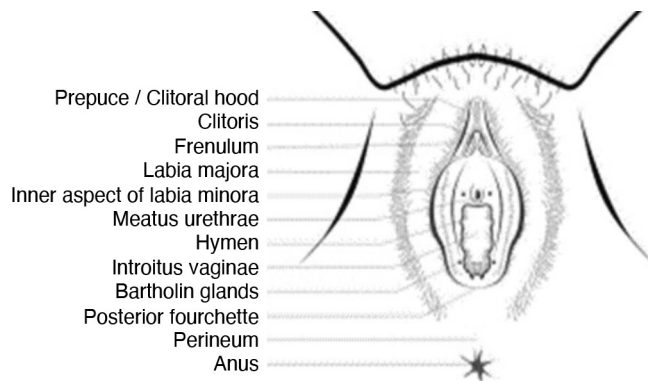

FIGURE 3 Graph of female external genitalia adopted from *Gynecologic Dermatology*.¹²

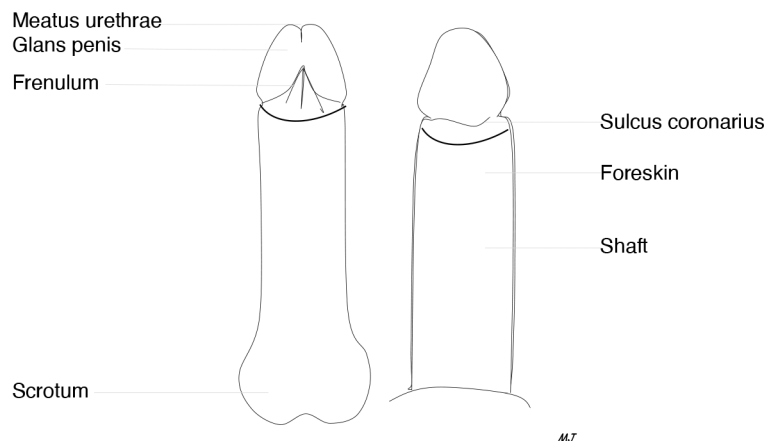

FIGURE 4 Graph of penile structures.

- Scarring may lead to architectural changes (e.g., resorption of the labia minora, fusing in the midline with burying, but not loss of the clitoris in women and, e.g., phimosis, a narrow meatus urethrae and a sclerotic frenulum breve in men)
- Follicular plugging (in extragenital LS)
- Post-inflammatory hyperpigmentation is not a common finding, but rather points towards the diagnosis of lichen planus

Physicians should be familiar with the various signs of LS. Some of the signs represent early, reversible signs others are permanent, non-reversible signs of LS

- Fissures/erosions are longitudinal/patchy ruptures of the skin surface.
- Ecchymoses are bleedings within the skin.
- Hyperkeratoses are patches/plaques of bright white skin with a 'powdery' appearance.



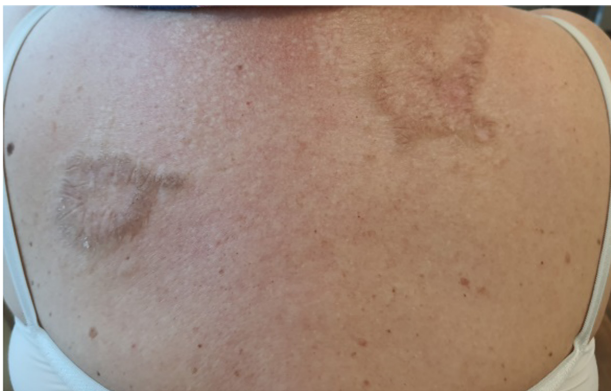

FIGURE 5 Porcelain like and hyperkeratotic LS at the back.

IMPORTANT: Hyperkeratoses must be distinguished from

- Sclerosis that are areas of yellowish/ivory white skin with a smooth/waxy/firm texture
- Pallor that are areas of pale whitish skin that differ from hyperkeratoses in that they are not 'powdery'. Sclerosis and pallor are usually permanent signs of genital LS, histological correlates need to be defined.

Complications

- Loss of self-esteem (e.g., concern about the genital appearance)
- Impaired quality of life
- Development of anogenital carcinoma (actual risk <5%)
- Development of clitoral pseudo-cyst
- Sexual dysfunction
- Urinary dysfunction
- Genital dysaesthesia

Mental health disorders are an underestimated complication of chronic genital diseases.¹⁰⁵ LS is shown to have a profound effect on mental health.¹⁰⁵ Parygina et al. report that mental health disorders were diagnosed in 22 (66.7%) patients with chronic vulval disease.¹⁰⁶ Mixed anxiety-depressive disorder and depressive episodes were diagnosed most frequently—in 36.4% and 22.7% of patients, respectively. The most significant risk factors for mental health disorders were duration of the disease and itching, followed by the severity of itching according to visual analogue scale (VAS) and itch severity scale (ISS). In addition, high scores of VAS regarding the effect of dermatoses on the quality of life are a risk factor for the formation of mental disorders. Sexual dysfunction, dysmorphology and affection of genital area were less important risk factors for mental health disorders. Patients with these predictors are recommended to consult a psychiatrist.

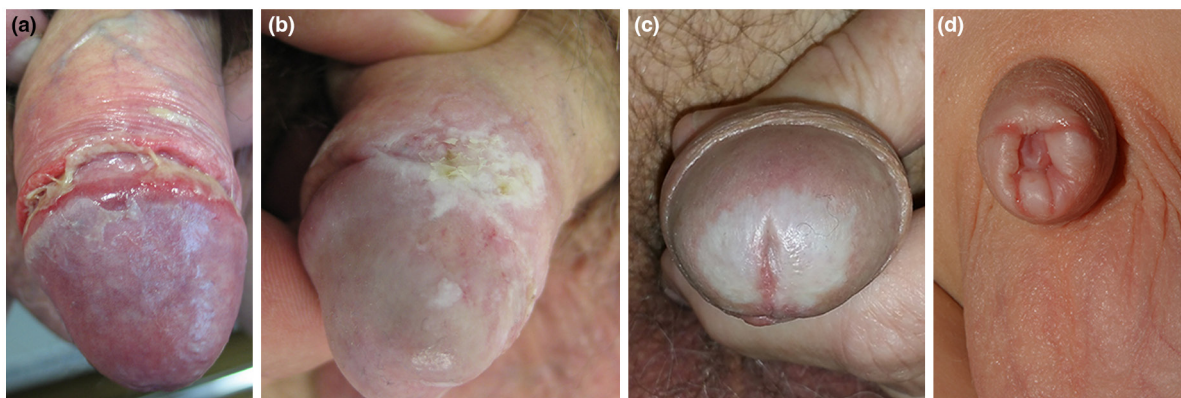

FIGURE 6 LS in males, (a) erosive LS at the sulcus and white lesions at the glans, (b) hyperkeratotic plaque at the sulcus, (c) pallor or sclerosis at the glans with the meatus affected by LS and (d) secondary phimosis in a boy.

TRIGGER FACTORS

There are hardly any high quality studies reporting potential triggering factors or risks for the development of LS; however, the following aspects are mentioned in the literature and require further investigation.

An increased risk of developing LS is described under the following circumstances:

Trauma

The appearance of new skin lesions on previously unaffected skin secondary to trauma is observed in LS (Koebner phenomenon).

Pelvic surgery, manoeuvres of the foreskin “mechanical reduction of the foreskin” performed at least 5-10 times per month and genital injury are thought to trigger LS in genetically predisposed individuals.^{6,21,29,58,107}

Baykal et al. describe development of LS on the sites of striae distensae and a surgical scar in a patient with coexistent morphea.¹⁰⁷ In a large series of paediatric LS, associations with trauma, autoimmunity, and infection were noted. LS may be associated with sexual abuse, possibly due to genital trauma.^{108,109}

Parental status

Parous women were at higher risk compared to nulliparous women.^{110,111} This finding was not significant when only married women were considered.¹¹⁰

Radiotherapy

Radiation-induced LS of the vulval region is reported after radiation for vaginal cancer.^{112,113}

Urine

The relevance of urine in the pathogenesis of LS is supported by several observations and studies; the exact mechanism of how urine may act in individuals with a probably genetic predisposition to LS has to be further investigated.¹¹⁴⁻¹²⁰

Gupta et al. reported six patients (three males and three females) with histologically-proven LS that showed relative sparing of the uncovered areas of the genitals, thereby suggesting that the occlusion of the genital skin may be playing a greater role in the causation of LS than is currently thought, in both sexes.¹¹⁴

A case series further strengthens the urinary occlusion hypothesis for the causation of male genital LS. It is important to recognize that urological interventions can create

incompetence of the naviculomeatal valve post voiding. In uncircumcised men, this creates a risk factor for male genital LS that was not previously present. Occlusion the phenomenon of Koebnerization and currently unelucidated epithelial susceptibility factors lead to inflammation, sclerosis and cancer. Patients and urologists should be aware of these possibilities and preventative measures instituted, for example, adaptive voiding habits and barrier protection.¹²⁰

Furthermore, a broken barrier function of the skin in atopic individuals may increase the risk factor ‘urine’.^{67,121}

Infections

Various genital infections are debated to be a trigger for LS. Vulvitis and urethritis were associated with LS in one study;¹¹¹ however, this was not confirmed in another.²¹

Borrelia burgdorferi

The hints towards *Borrelia burgdorferi* as a trigger in LS are impressive and accumulating but remain conflicting.

Using focus-floating microscopy, Eisendle et al. detected *Borrelia* species in 38 of 60 cases (63%) of LS and in 61 of 68 (90%) of positive controls of classic borreliosis, but *Borrelia* species were absent in all negative controls. *Borrelia* species were detected significantly more often in early inflammatory-rich (31 of 39 [80%]) than in late inflammatory-poor (7 of 21 [33.3%]) cases ($p=0.001$). Polymerase chain reaction findings were positive in 25 of 68 positive controls (37%) and negative in all 11 cases of LS and all 15 negative controls.¹²²

Furthermore, investigations by Aberer et al. support the hypothesis that some *Borrelia* species enhance collagen mRNA expression and can stimulate growth factors responsible for increased collagen production.¹²³

There are few reports about antibiotic treatment in LS; however, doxycycline, penicillins and cephalosporines were successfully used.^{98,124,125} This warrants further studies.^{122,126,127,128,129,130,131,132,133,134,135,136,137,138,139,140,141,142,143,144,145,146,147,148,149,150,151,152,153}

Mycoplasma

Mycoplasma infection is thought to be a potential cofactor in LS.^{154,155}

Both PCR and ELISA proved a significant presence of *Mycoplasma* when compared to controls in patients with LS (PCR positivity: 48/51 vs. 12/40, $p<0.01$; ELISA positivity 22/40 vs. 5/26, $p<0.01$), while only PCR data showed significant difference between morphea patients and controls (17/20 vs. 12/40, $p<0.01$): these cases had no significant *Mycoplasma* antibody positivity.¹⁵⁵

Viral infections

Pilatz et al. provided evidence that HPV is usually not present in the foreskin of boys with persistent phimosis after their first year of life and that topical glucocorticoid treatment failure is not associated with HPV or any specific histopathological changes (LS). These results showed no relationship between HPV and LS and are in accordance with the literature.¹⁵⁶⁻¹⁵⁹

Epstein–Barr virus was found in a preliminary study; the follow-up will elucidate whether EBV could play a role in LS. Hepatitis C virus infection and *Helicobacter pylori* are described in single reports to be associated with LS.¹⁶⁰⁻¹⁶²

Microbiome

Alterations of the microbiome may also play a role in the development or chronic course of LS. There are recent studies that demonstrate the role of a dysbiosis in the pathogenesis of LS and correcting the composition of the microbiome may be applicable in supplementary LS therapy by targeting the restoration of the beneficial flora.¹⁶³⁻¹⁶⁷ Interestingly, urinary infections and use of absorbents (panty liners) are also reported to be more common in symptomatic LS patients.¹⁶⁸

Psychological factors

Genital LS has an enormous impact on the patient's psychological and sexual wellbeing. There are some studies that investigated the topic and usually highlight the impact of LS on the patient's quality of life; the psychological constitution as a risk factor is, for example, studied by Grasso et al.¹⁶⁹⁻¹⁷¹

Grasso et al. investigated anxiety as risk factor for vulval LS and describe that women ($n=25$) suffering from LS already have a psychic labile condition with an anxiety degree that will impact on the variability and the progress of LS and could have a causal role in the development of the disease.¹⁶⁹

Hormones

Data by Günthert et al.¹⁷² suggest that disturbance of the androgen dependent growth of the vulvar skin by oral contraceptive pills (OCP) and especially by OCPs with antiandrogenic properties might trigger the early onset of LS in a subgroup of susceptible young women.

BMI/DM/CAD/smoking

People with a family history of diabetes mellitus (DM) and men with elevated body mass index (BMI), diabetes mellitus, coronary artery disease (CAD) and smoking were at increased risk of developing LS.^{21,70,93,173}

Development and chronicity of LS may not be a purely dermatologic condition, but may be associated or confounded by systemic disease or vascular compromise like CAD, DM and smoking.

Also, Virgili et al. found that overweight and obesity, blood hypertension, hypothyroidism and an educational attainment equal or above upper secondary school level were more frequent among the study patients with LS than among the general Italian population. Moreover, a family history of genital LS was reported more frequently than expected among patients with genital LS. These factors were similar in males and females. The disease tended to occur later in females than in males.²²

However, Sideri et al. were not able to support this hypotheses, as no difference was observed in their distribution of cases and controls with reference to education, smoking habits, body mass index and previous history of diabetes.¹¹⁰

Buried penis has been reported as a trigger on several occasions, as has risk of recurrence of LS after surgery in obese males.¹⁷⁴⁻¹⁷⁸

Food

Multiple conditional logistic regression analysis showed that vulval dystrophy was positively associated with eating hot (spicy) food (OR = 2.55, 95% CI: 1.24–5.25), mood (OR = 4.27, 95% CI: 1.96–9.29), order of pregnancy (OR = 3.37, 95% CI: 2.11–5.40), vulvitis (OR = 6.74, 95% CI: 2.66–17.09) and urethritis (OR = 11.02, 95% CI: 1.01–120.19).¹¹¹

Eating pork is reported to possibly worsen symptoms of LS.¹⁶⁸

Medication

A study by Alharbi confirms the association between Immune Checkpoint Inhibitors (ICIs) and LS and lichen planus.¹⁷⁹ Corticosteroid (local/systemic or both) and calcineurin inhibitor treatment might improve patients' pain and prevent the progression of adverse events. In addition, some cases require ICI cessation to achieve complete remission. Finally, LS and lichen planus should be included as a part of the immune-related side effects of checkpoint inhibitor medications.

Protecting factors

There was no association between retinoids and risk of vulval LS, but intake of carotenoids was inversely and strongly associated with vulval LS.¹¹⁰

DIAGNOSIS

The diagnosis of LS is usually made according to the characteristic clinical appearance. In typical cases, a biopsy may

not be needed, but many clinicians prefer to take a biopsy at presentation. In children, a biopsy of genital skin is not usually performed, because it may be very traumatic for the child. A biopsy should be performed if the clinical diagnosis is uncertain, dysplasia/carcinoma is suspected or if there is failure of first line treatment, also in children.^{10,180}

Clinical and pathological correlation is essential. In early disease, histology can be non-specific.

Further investigations

Investigation for autoimmune disease should be done if clinically indicated, because some diseases (e.g., thyroid disease, pernicious anaemia, vitiligo and diabetes mellitus) are associated with LS in females.⁵⁵ These conditions may be asymptomatic. Skin swabs for bacterial, fungal or viral infection are only useful to exclude co-existing infection, if there are symptoms or signs suggestive of this. Patch testing, an epidermal test on the back to prove a contact allergy, is rarely required and only if secondary (medicament) allergy is suspected. The advice of a dermatologist should be sought.

LS in children

Special attention has to be paid to children with anogenital disease, and it has to be kept in mind that children are not 'little adults'.

A child friendly setting must be created. Talking about anogenital problems may be even more difficult for children than for adults. Children should be accompanied by a person they trust and they should be allowed and encouraged to talk about their complaints in their own words.

A safe environment needs to be created. The investigation of the anogenital site should be performed by an experienced physician who knows the disease, the anatomy of the genitals in children and who knows how to deal with children.

The investigation of girls should not be performed using a gynaecological chair, as this may humiliating and may cause anxiety, an examination table is more appropriate. Explain what you are about to do and ask the child for its consent.

If the clinical picture is not diagnostic and you consider a biopsy weigh the pros and cons. Sometimes, a second visit after a few months' time will offer a clearer picture, or discuss the case in an interdisciplinary team, or refer to an experienced colleague. A biopsy is the ultimate action and should be avoided whenever possible.

Explain the disease and its treatment in words the child is able to understand, demonstrate where ointments need to be applied and explain the importance of long-term follow-up.

DIFFERENTIAL DIAGNOSES

Mucosal or erosive lichen planus is the main differential diagnosis. Inverse psoriasis, eczema/lichen simplex, non-specific balanoposthitis, vitiligo (particularly difficult in children), morphoea, graft-versus-host disease (GvHD), autoimmune bullous diseases, plasma cell vulvitis/balanitis, Paget disease, LSIL/hSIL and SCCs may show clinical features resembling LS. If the diagnosis is in doubt, a biopsy has to be performed.¹⁸¹ For more information on diseases that need to be differentiated, the IUSTI guideline may be consulted.¹⁸²








One interesting case report describes an erosive vulvovaginitis, histologically not compatible with LS or lichen planus but associated with an intralesional *Borrelia burgdorferi* infection, it resolved after 5 months of treatment with topical clindamycin and oral doxycycline.¹⁴¹

Infections and a contact dermatitis may be superimposed, and these should be identified and treated.

FEATURES OF EXTRAGENITAL LICHEN SCLEROSUS

In contrast to genital LS, extragenital disease is much less frequent, and it affects approximately 10%–20% of patients with LS.⁶ It predominantly occurs in women, with a reported female/male ratio of 7:2.¹⁸³ Extragenital LS without concomitant genital disease is very rare. Extragenital LS and morphoea share clinical similarities, and intraindividual coexistence of both conditions is reported.¹⁸⁴ Clinically, extragenital LS appears as porcelain-like polygonal papules or plaques (Figure 5). Several morphologic variants have been reported for extragenital LS, including bullous, ulcerative, annular, desquamative, teleangiectatic, angiokeratomatous, verrucous and vitiligid LS.¹⁸³ In bullous extragenital LS, blister formation might be explained by two mechanisms. Firstly, stability of the basal membrane zone is disrupted by interface dermatitis-induced liquefaction degeneration of the basal layer. Secondly, oedema of the papillary dermis disrupts the collagen fibres and flattens the rete ridges.¹⁸⁵ The majority of lesions are asymptomatic or accompanied by mild itching. In widespread extragenital LS affecting several anatomical sites, cutaneous atrophy and sclerosis might cause substantial discomfort. Extragenital LS can affect the entire body, but predisposed anatomical sites include the trunk (sub-mammary, abdomen, buttocks, shoulders, wrists and chest) and proximal extremities.¹⁸⁶ The head (e.g., eyelids, forehead or scalp) is rarely affected.¹⁸⁷⁻¹⁸⁹ Bullous LS is predominantly located in sites that are prone to trauma, for example, the belt region. Blister formation in extragenital LS can become haemorrhagic and may lead to superficial erosions and complicating secondary bacterial or fungal infections.¹⁹⁰ The Koebner phenomenon is a recognized feature of extragenital LS. Scarring, trauma or tattoos have been reported in association with extragenital LS.^{191,192}

PATIENT EDUCATION PROGRAMS

We recommend that patients are educated and followed up by a physician experienced in lichen sclerosis.	↑↑	100% agreement  (16/16) Consensus-based
We recommend that lichen sclerosis patients are guided and supported in dealing with lichen sclerosis in daily life and sexual health.	↑↑	100% agreement  (15/15) Consensus-based
We recommend that lichen sclerosis patients are made aware of patient organisations and their offers, if available.	↑↑	100% agreement  (16/16) Consensus-based
We recommend that lichen sclerosis patients receive information regarding the anatomy of the affected sites.	↑↑	100% agreement  (16/16) Consensus-based
We recommend providing a written information and online information, e.g. information brochures or flyers to lichen sclerosis patients.	↑↑	100% agreement  (16/16) Consensus-based
We recommend that lichen sclerosis patients are specifically educated about the benefits and safety aspects of each treatment option proposed.	↑↑	100% agreement  (16/16) Consensus-based
We recommend that lichen sclerosis patients are motivated and guided to perform self-examinations.	↑↑	100% agreement  (16/16) Consensus-based

LS is a chronic disease which can have significant complications that affect quality of life including sexuality. It is necessary for patients to be educated so that they can effectively manage their condition. Patient organizations meet these needs for some patients; a new development are patient education programs offered at hospitals.

We recommend the following minimum standard of patient education:

Minimum standard of patient education

Information and guidance for patients with LS are important and indispensable and should be continued throughout diagnosing and treating LS. There will be different phases with different accents, and repeated information helps to understand what happens.

- **Diagnosis.** Usually, the LS diagnosis is made by a physician taking the patient's history and examination.
 - When examining the patient, always provide the patient a hand mirror so that you examine the anogenital area together, and explain what you see: signs/changes caused by LS.
 - At the time of diagnosis, most patients are overwhelmed and not able to focus and concentrate. Explain at least: LS is a chronic, inflammatory disease, affecting mainly the anogenital site. The gold standard of treatment is topical corticosteroids.
 - A short-term follow-up appointment after diagnosing will give the patient a chance to pose further questions and supports compliance. Offer the patient to bring an accompanying person to the appointment.
- **Anatomy.** Most patients don't know much about the genital anatomy. In order to treat themselves properly, patients need to get informed about their anogenital region.
 - Male patients: Mostly the foreskin, frenulum, glans and urethral opening are affected, in rarer instances the urethra. Explain that the foreskin and the meatus can become tight causing problems when urinating and during sexual activities. Use a drawing or picture to explain.
 - Female patients: Make a drawing of the vulva and explain the different parts, such as labia minora and majora, urethral opening, clitoris and clitoral hood, introitus and hymenal parts, perineum and anus; see chapter diagnosis of the guideline. Explain that the clitoris can become covered by the clitoral hood. Show a drawing of the clitoral body and explain, that most of the clitoral complex is internal, and that sexual stimulation of the clitoris remains possible.
- **The disease LS.** Every patient needs to be informed and educated about symptoms and signs of LS, potentially irritating factors (cleaning habits, cloths, micturition/voiding, defaecation and intercourse), the chronic nature of LS, the potential progression of the disease and the importance of self-examination. So, it is important to explain to every patient:
 - The most frequent anogenital complaints are itching in females and pain in males.
 - Skin in anogenital LS can become fragile, eroded, thickened and/or sclerotic and may bleed.
 - Urination and defecation can be (come) painful (irritating). Rinsing with a bottle of water during urination will dilute the urine and make urination more comfortable.
 - Alternatively, the skin may be protected with some greasy ointment, for example, Vaseline, before urination, defaecation or taking a shower.

- Hypertonia of the pelvic floor muscles as a result of pain can worsen micturition/defaecation and sexual penetration in females.
- Avoiding mechanical triggers like tight clothing or hard bicycle saddle can help to reduce the pain.
- Provide written information, for example information leaflets from patient organizations.
- Point out meaningful websites*with information from a patient association.
- Treatment of LS. LS seems to be rather under- than over treated.¹⁹³ With the help of good information and education about the use of topical corticosteroids (TCS) adherence to therapy can be promoted. Inform your patient about the following:
 - Potent or ultrapotent TCS (see chapter treatment in the second part of the guideline) are the first-choice treatment to suppress inflammation. Treatment with TCS, is recommended to be used long term, a single of treatment is not sufficient.
 - Point out that the warning of side effects in the instruction leaflet of TCS may be ignored in the treatment of LS.
 - Half a fingertip of potent or ultrapotent TCS is sufficient, this must be applied to all sites that are affected by LS.
 - Daily use of greasy ointments, in particular in females, is necessary to protect the skin (as often as desired, but at least once a day). Explain about different types of emollients and let the patient find out what works best for her/him.
 - LS is a chronic disease which needs long-term treatment and follow-up.
- Self-examination of the anogenital skin. The patient needs to know what is healthy and what diseased skin, so tell the patient:
 - Regular inspection of their anogenital skin, if necessary by using a hand mirror or taking a photograph of the anogenital skin with a mobile phone, is necessary to observe any possible change. A physician should be seen in case suspicious changes are noticed (e.g., wounds that won't heal, thickened skin that doesn't resolve).
- Quality of Life (QoL). Anogenital LS may influence the QoL, affecting daily life like work, social activities, partnership or sexuality.^{194,195} So inquire if patients experience any problems in daily life, ideally by introducing as follows:
 - ‘We know from other patients and studies that LS can cause problems in (quality of) life. Are there things you would like to ask or discuss? E.g. changes in mood, sleeping problems, anxiety, depression, suicidal thoughts?’
 - ‘Does your partner have any questions/concerns?’
 - ‘Would you like more support, such as a referral to a psychologist or sexologist?’
 - Inform about national patient organizations, if available.
- Sexuality/ sexual health. Anogenital LS may influence sexuality because of the location of the disease in the anogenital site and the changes caused by LS. So inquire if patient experience any problems or have any questions concerning their sexuality and explain and inform as follows:

For females:

- Labia minora may become shorter, disappear and may fuse; the clitoral hood may cover the clitoris. These changes may lead to a narrowed introitus; in addition, the skin may become tight, and intercourse can become painful or impossible.
- Unaroused intercourse should (always) be avoided; sexual desire and arousal/lubrication and relaxation of the pelvic floor muscles is required.
- Lubricants—preferably hypoallergenic, for example, silicone based or petroleum based (white soft paraffin, Vaseline, glycerine)—and change of coitus position can help. Do not use emollients containing petroleum jelly in combination with condoms, because that reduces their reliability.
- Fused labia/clitoral hood over the clitoris do not directly cause problems reaching orgasm; but can reduce arousal due to fear and/or pain and result in problems reaching orgasm. A flat vibrator may be helpful for soft external stimulation to enhance vulval blood flow.
- A risk of ongoing painful intercourse can be sensitization/hypersensitivity of the vulva and hypertonicity of the pelvic floor muscles.
- There is little evidence if stretching of the introitus (with fingers, dilators or penetrative sex) will harm and lead to worsening of LS (Koebner phenomenon) or if stretching will prevent narrowing of the introitus in the long-term.
- An alternative for painful coitus is non-coital sex. Inform that women (and their partner) can make the choice to give up intercourse; if feelings of guilt or shame hamper that decision, point at possibility of guidance by sexologist or medical psychologist.
- Surgical intervention is only applied if structures are fused and cause substantial problems. LS in females cannot be cured by surgery and recurrences are frequent!

For males:

- Friction of foreskin, glans and urethral opening can become painful during manual, oral and penetrative sex. Ejaculation can be irritating if the urethra is affected by LS. Lubricants and/or condoms can help. Lubricants/emollients containing petroleum jelly in combination with condoms reduce their reliability.
- Urine is thought to be an important trigger in LS; therefore, men are advised to remove the last urine drop after urination carefully and possibly protect the skin with greasy emollients before and after urination.
- Surgical interventions, like circumcision, are recommended if topical treatment fails. This needs to be discussed with a specialized physician.
- Ask the patient: Do you want (more) support or a referral to a psychologist or sexologist? (You may have some colleagues you can refer to because it is often difficult to find such specialists.)
- Referral. Because of the impact of LS on quality of life and sexuality, the patient (and partner) should be informed

about the possibility of guidance/treatment and may be referred to a specialist like psychologist (in case of problems like shame, guilt, depression), sexologist (in case of sexual problems) or pelvic physiotherapist (in case of pelvic floor hypertonia).

- Patients need to have easy access to a list of physicians who are familiar with LS, and free contact information on the internet should be made available to all patients.

Lichen sclerosis patient organizations/Websites

Austria: www.lichensclerosus.at.

Denmark: www.lichensclerosus.dk.

France: www.lichensclereux.fr.

Germany: www.lichensclerosus-deutschland.de/home;
www.verein-lichensclerosus.de.

Italy: www.lisclea.it.

Netherlands: www.lsnederland.nl/www.lichensclerosus.nl.

Switzerland: www.lichensclerosus.ch.

United Kingdom: www.lichensclerosus.org (no membership fee or annual meetings, only a website with information).

INTERDISCIPLINARY MANAGEMENT



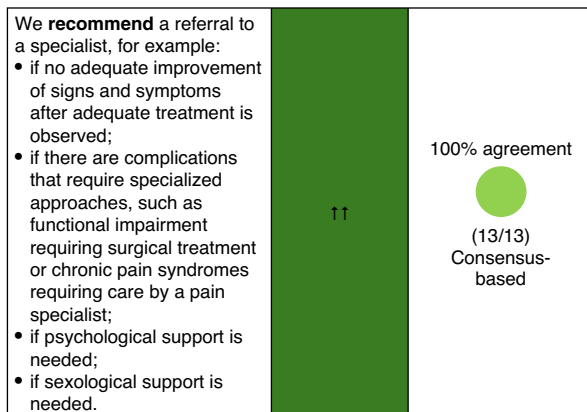

When should patients be referred to another specialty or a physician specialized in LS?

LS affects the skin and anogenital mucosa in men and women, adults and children. Thus, LS occurs in a diverse population (men, women, adults and children) and has a huge impact on physical and psychological health because of the involvement of the anogenital site, the chronicity of the disease and complications that may occur.^{182,196,197,198,199} The care of patients with LS is, therefore, shared between general physicians, paediatricians, dermatologists, gynaecologists,

urologists, paediatric surgeons, psychologists, sexologists and physiotherapists. However, not each physician is equally familiar with LS in particular if complications occur. A multidisciplinary approach is mandatory in order to achieve adequate care and a referral is recommended:

- if a physician is not familiar with inflammatory anogenital diseases, for example, LS,
- if no adequate improvement of signs and symptoms after adequate treatment is observed,
- if there are complications that relate to other specialties, for example, patients, seen by dermatologists, who need specialized surgical intervention because of anal, meatal, urethral or introital strictures or patients seen by urologists who have not had adequate topical treatment for LS may be referred to a physician specialized in topical medical treatment (e.g., dermatologists/gynaecologists),
- if transition to adult medicine is necessary,
- if psychological and/or sexological support is needed.

Is there a need for interdisciplinary clinics?

Interdisciplinary clinics for the care, with an integrative approach, of patients with anogenital LS exist in several countries, for example, in the Netherlands, Denmark and the United Kingdom <https://bssvd.org/>.²⁰⁰ This means that physicians of different specialties see the patient simultaneously during a consultation.





However, interdisciplinary clinics are costly and should therefore be reserved for special circumstances.

In favour of interdisciplinary clinics is a more comprehensive management, (a) giving the possibility to discuss potential options of care in case the disease is about to lead or already led to complications like strictures and cancer and (b) the possibility to provide a summarized, less conflicting information for patients. As a result, they may even be cost-saving if handled with care. We see the need for interdisciplinary clinics in the following situations to discuss the diagnosis, therapeutic approach and follow-up:

- if no adequate improvement occurs despite optimal treatment,
- to clarify special issues, for example, sexual abuse,
- if complications like strictures causing problems with urination or intercourse and
- if cancer development is an issue.

Ideally patients in these special situations are seen in an interdisciplinary clinic; however, if this is not possible due to local circumstances, an interdisciplinary referral needs to be arranged.

IMPROVEMENT OF CARE

We recommend raising awareness in the general population about lichen sclerosis.	↑↑	100% agreement  (14/14) Consensus-based
We recommend raising awareness among health care professionals about lichen sclerosis.	↑↑	100% agreement  (14/14) Consensus-based
We recommend that specialists document the signs and symptoms well, ideally taking a photo whenever required, and informing their colleagues to whom a referral is made of their findings.	↑↑	100% agreement  (13/13) Consensus-based
We recommend that a list of physicians with experience in lichen sclerosis is made available to patients and referring doctors.	↑↑	>75% agreement  (12/13) Consensus-based

Current situation

LS patients experience large differences in their care:

Some patients are seen at departments of Gynaecology or Dermatology at hospitals that may or may not be specialized in LS, others are seen by their gynaecologist or dermatologist, again who may be or not specialized in LS, and others are seen by their general practitioner.

However, many physicians do not know the disease or they do not have enough knowledge of the care of the disease. There is therefore a delay in making the diagnosis possibly leading to complications of LS (scarring/cancer development). This lack of knowledge also creates insecurity and anxiety in patients.

Access to physicians specialized in LS would help to diagnose the disease early and help the patient to better understand and treat their disease, this also improves compliance.

CONCLUSION 'AWARENESS & EDUCATION'

The general population needs to be educated about the existence of LS to recognize signs and symptoms early so LS can be treated as early as possible. Early treatment may prevent scar formation and cancer development.⁶¹

Physicians need to be educated about LS to recognize signs early and be able to initiate treatment as early as possible. In doubt, they need to refer patients to a specialist in LS.

Specialists should document signs and symptoms well, ideally take a photograph in the beginning, and inform colleagues about their findings (including a photograph) to guarantee support in care and educate.

Long waiting times for visits to specialists for LS could be bridged by educating general practitioners and local specialists.

A list of physicians specialized in LS should be made widely available to patients and referring physicians.

The ideal scenario is an interdisciplinary team or a LS centre with a team of specialists, including gynaecologists, dermatologists, urologists, physiotherapists, psychologists and sexologists, depending on the individual need of the patient, to provide individualized advice of care.

Need: Studies that evaluate the effect of care by specialists vs. non-specialists; the effect of interdisciplinary clinics on care and economic implications.

Interdisciplinary team: gynaecology, dermatology, urology, paediatric surgeon, specialized pathologist/dermatopathologist, general practitioner, psychologist/sexologist, pelvic floor therapist.

FUTURE RESEARCH

In a James Lind Alliance Priority Setting Partnership, physicians and patient representatives determined the 'Top 10 uncertainties' to be addressed in future research.²⁰¹ The list below is based on identified uncertainties and is complemented by additional important research questions.

Important research questions:

Diagnosis

- What is the best way to diagnose LS?
- On what criteria should the diagnosis be based upon?

Pathophysiology

- What is the precise pathomechanism in LS?
- Is LS an autoimmune disease?^{202,203}
- Developments of in vivo and in vitro models of LS (such as already available for psoriasis²⁰⁴ or atopic dermatitis²⁰⁵) are needed for translational research.
 - Such models could be crucial to deepen the understanding of the disease mechanisms in LS and to identify novel therapeutic targets.
- What are the pathophysiological similarities and differences between LS and lichen planus?
 - Why do some patients have an overlap between LS and lichen planus?
 - Does overlap between LS and LP exist or has an individual patient only one disease, how to define overlap between LS and LP?
 - Will anti-inflammatory treatments investigated for lichen planus (e.g., apremilast, JAK inhibitors or

anti-IL-17 antibodies) and morphea (clinical trial using Dupilumab) be candidates for the treatment of LS?

Risk factors

- What are potential risk factors or triggers for LS?²² (see also chapter trigger factors)
 - Can their avoidance prevent the development or progression of the disease?
 - Is there a link between microbiota and LS?²⁰⁶

Genetics

- Genetic sequencing studies are needed to determine if there is a genetic link

Gender and age differences

- Is the pathomechanism of LS the same in men and women, children and adults?
- Can treatment recommendations be adopted from one sex to another and from adults to children?^{207,208}

Cancer

- Why is LS associated with an increased risk of genital cancer?
 - How to detect LS patients with increased cancer risk?
 - What are predisposing factors for the development of genital carcinomas in LS patients?
 - Are there reliable early clinical indicators that suggest the development of cancer in LS patients?
 - Are there early features, for example, histopathological and detectable precursor markers (e.g., p53 and Ki-67) for malignant transformation?^{209,210}
 - How can the risk of genital cancer development be decreased in genital LS?
 - Can adequate therapy reduce the risk of cancer development in LS patients?⁶¹

Course of LS

- How to avoid anatomical changes, which often lead to a poor sexual life and have an high impact on quality of life
- Are there distinct patterns of LS or is there only one 'LS'? for example, are hypertrophic variants, genital/extragenital LS/scarring/non-scarring LS all the same disease?
- How often does LS in children (boys and girls) persist in adulthood?
- Should all children with LS be followed up in adulthood and for how long?
- Does it make sense to stage LS and is there a histological and clinical correlation of the changes?²¹¹ Or is it better to just describe the clinical changes and their progression in a defined and systematic manner, as outlined in Kirtschig

& Cooper p.26, Figure 5.1.¹² and Meuli 1994 describing the progression of penile changes.⁸³

Treatment

- More randomized controlled trials are needed to determine if new treatment options are effective and in whom. This concerns in particular the following treatment options:
 - Oral Doxycycline (see chapter trigger factors and chapter future research in the second part of the guideline)
 - Adipose tissue stromal vascular fraction²¹²
 - Energy-based modalities such as the fractional CO₂ laser treatment (see chapter treatment in the second part of the guideline)
 - Treatment with Polydeoxyribonucleotide²¹³
 - Platelet-rich plasma²¹⁴ (see also chapter treatment in the second part of the guideline)
 - Photodynamic therapy (see chapter treatment in the second part of the guideline)
 - High intensity focused ultrasound
 - Hyaluronic acid applications/combined with oxygen.²¹⁵
 - Biologics (e.g., TNF alpha inhibitors) and small molecules (e.g., Apremilast (Phosphodiesterase-4-Inhibitor), Janus kinase inhibitors, topical JAK inhibitors, Dupilumab anti-IL-4/ IL-13, Tralokinumab anti-IL-13, Nemolizumab IL-31RA, Rituximab anti-CD 20, anti-IL-17 and anti-IL-31) which might possibly interfere with the pathophysiology of LS (see chapter upcoming treatments in the second part of the guideline)
 - Cold atmospheric pressure plasma.^{216,217} Are there key mediators that could potentially be targeted therapeutically?²⁰³
 - When, in whom and what surgical treatments should be offered for LS?
 - Is it necessary to continue treatment for patients with LS who do not have any symptoms and/or signs of disease activity? A randomized controlled trial is underway that addresses this question <https://www.fundingawards.nihr.ac.uk/award/NIHR135121>
 - MC2 Therapeutics has patented and initiated development of drug candidates for chronic kidney disease associated pruritus (Stages 3–5) and LS. The pathogenesis of genital LS is possibly driven by chronic urine exposure leading to nerve changes and skin damage caused by carbamylation. A leading drug candidate is an effective isocyanate scavenger demonstrating >90% inhibition of protein carbamylation and counteracting the morphological skin changes induced by carbamylation. This may offer new treatment approaches. https://www.prnewswire.com/news-releases/mc2-therapeutics-announces-breakthrough-discovery-with-the-potential-to-help-millions-of-people-suffering-from-urea-associated-skin-diseases-301615674.html?tc=eml_clear_time.
- What role does complementary therapy play in LS? Many forms of alternative medicine are offered to patients;

however, they are usually not well investigated and must not replace gold standard treatment. Aromatherapy, using, for example, essential oils and other aroma compounds, is such an attempt; however, there are no studies available that support its benefit in the treatment of LS. Well-designed studies are needed.

Core outcome set

- There is a lack of standardized, mandatory outcomes that are recorded by all clinical trials, and therefore, trial results are not comparable in meta-analyses. The development of a core outcome set (COS) has been initiated.²⁰¹ Outcomes consist of ‘domains’ (what to measure) and ‘instruments’ (how to measure). Consensus was met in 2022 for the domains ‘quality of life – LS specific’, ‘symptoms’ and ‘clinical (visible) signs’, and *this* needs to be further developed.²¹⁸
- www.nottingham.ac.uk/go/CORALS

Patient care

- When do we need an interdisciplinary approach in the care of LS? (see also chapter improvement of care)
- How to organize the transition of affected children to adult medicine after puberty?²⁰⁸
- How to reduce the diagnostic delay in LS?²¹⁹
- Awareness: How to best inform patients, clinicians and nursing staff about LS?

STRENGTHS AND LIMITATIONS

The vision of this guideline was to provide a comprehensive evidence-based update on all aspects of LS care with high relevance to the practising clinicians.

The formal structure of the guideline document has been changed to follow the structure and style of the EuroGuiDerm guidelines, and this reflects the latest methodological rigour in guideline development.

We assembled a guideline development group (GDG) that included clinical and methodological experts from across Europe, including patients. Our clear conflict of interest policy has created more transparency.

The biggest drawback of this guideline is the lack of randomized controlled trials performed in LS. Topical corticosteroids remain the gold standard; however, in recent years, interest in LS increased and new treatment approaches are in development, and this may mean that this guideline will soon be outdated.

AFFILIATIONS

¹Medbase Health Centre, Frauenfeld, Switzerland

²Department of Dermatology, Venereology and Allergology, Division of Evidence-Based Medicine (dEBM), Charité – Universitätsmedizin Berlin, Corporate Member of Freie Universität Berlin and Humboldt-Universität zu Berlin, Berlin, Germany

³Department of Dermatology, Venereology, and Allergology, HELIOS St. Elisabeth Hospital Oberhausen, Oberhausen, Germany

⁴Centre of Evidence Based Dermatology, University of Nottingham, Nottingham, UK

⁵Gynäkologisches Tumorzentrum St. Anna, Lucerne, Switzerland

⁶Department of Dermatology, Erasmus University Medical Center, Rotterdam, The Netherlands

⁷Office for Paediatric Surgery, Bonn, Germany

⁸CenSeRe (Centre for Psychological, Relational, Sexual Health), Voorschoten, The Netherlands

⁹Section of Dermatology and Infectious Diseases, Department of Medical Sciences, University of Ferrara, Ferrara, Italy

¹⁰Department of Dermatology, University Hospital Basel, Basel, Switzerland

¹¹The Danish Lichen Sclerosus Association, Hørve, Denmark

¹²Department of Dermatology, Mater Dei Hospital, Msida, Malta

¹³Center for Pediatric, Adolescent and Reconstructive Urology, Medical Faculty Mannheim, University of Medical Center Mannheim, Heidelberg University, Mannheim, Germany

¹⁴Centro Chirurgico Toscano, Arezzo, Italy

¹⁵Department of Dermatology, Chang Gung Memorial Hospital, Taoyuan, Taiwan

¹⁶College of Medicine, Chang Gung University, Taoyuan, Taiwan

¹⁷Department of Dermatology, Centre for Genital and Sexually Transmitted Diseases, University Hospital Saint Louis, Paris, France

¹⁸The Swiss Lichen Sclerosus Association, Switzerland/Verein Lichen Sclerosus e.V., Dottikon, Switzerland

¹⁹Department of Dermatovenereology, Helsinki University Hospital, Helsinki, Finland

²⁰The German Lichen Sclerosus Association, Germany

²¹Department of Dermatology and Venereology, Copenhagen University Hospital, Bispebjerg Hospital, Copenhagen, Denmark

²²Department of Urology, IRCCS Humanitas Research Hospital, Rozzano (MI), Italy

²³German Center for Infections in Gynecology and Obstetrics, at Helios University Hospital Wuppertal– University Witten/Herdecke, Wuppertal, Germany

²⁴Department of Dermatology, University Medical Center of Liège, Liège, Belgium

²⁵Department of Paediatric Urology and Clinic St. Hedwig, University Medical Centre of Regensburg, Regensburg, Germany

²⁶Department of Women's Health, Women's University Hospital Tuebingen, Tuebingen, Germany

²⁷Diagnostic and Research Institute of Pathology, Medical University Graz, Graz, Austria

²⁸Department of Dermatology, Venereology and Dermatocology, Semmelweis University, Budapest, Hungary

²⁹Department of Dermatology and Venereology, Ordensklinikum Linz Elisabethinen, Linz, Austria

³⁰Department of Dermatology, Haukeland University Hospital, Bergen, Norway

³¹National and Kapodistrian University of Athens, Faculty of Medicine, 1st

Department of Dermatology-Venereology, Andreas Sygros Hospital, Athens, Greece

³²Department of Dermatology and Venereology, University Hospital

“Alexandrovska”, Medical University – Sofia, Sofia, Bulgaria

³³Department of Gynaecology, University Medical Centre Hamburg-Eppendorf and Centre for Colposcopy and Vulvovaginal Disease Jerusalem Hospital Hamburg, Hamburg, Germany

ACKNOWLEDGEMENTS

The authors like to thank the physicians and specialists who contributed to the development of this guideline. We especially thank the British Association of Dermatologists for providing the data from their systematic review. They kindly agreed to utilize and update this data, which formed the evidence base for our guideline.

FUNDING INFORMATION

This EuroGuiDerm guideline was funded through the EuroGuiDerm Centre for Guideline Development. The European Dermatology Forum is responsible for fundraising and holds all raised funds in one account. The EuroGuiDerm Team is not involved in fundraising or in the decision-making on which guideline (GL) or consensus statement (CS) development is funded. The decisions on which GL/CS is funded are made by the EuroGuiDerm

Board of Directors independently. The EDF or any other body supporting the EuroGuiDerm is never involved in the guideline development and had no say on the content or focus of the guideline.

CONFLICT OF INTEREST STATEMENT

This is a brief summary of the update of the EuroGuiDerm Guideline on Lichen sclerosis. For the complete guideline, methods report (including COI disclosures) and evidence report see <https://www.guidelines.edf.one/edf-guidelines-and-consensus-statements>, the evidence and methods reports are also provided as Appendix S1 to this publication.

DATA AVAILABILITY STATEMENT

The data that support the findings of the systematic review are available in the evidence report of the guideline (<https://www.guidelines.edf.one/edf-guidelines-and-consensus-statements>).


ORCID

G. Kirtschig  <https://orcid.org/0000-0002-1433-2407>

M. Kinberger  <https://orcid.org/0000-0002-7673-9974>

C. C. Chi  <https://orcid.org/0000-0001-5699-0283>

J. N. Dauendorffer  <https://orcid.org/0000-0001-7763-7323>

M. Sárdy  <https://orcid.org/0000-0003-4306-5093>

A. Tsiogka  <https://orcid.org/0000-0002-6853-9788>

R. N. Werner  <https://orcid.org/0000-0003-3209-1392>

REFERENCES

- Schünemann H, Brożek J, Guyatt G, Oxman A. GRADE handbook for grading quality of evidence and strength of recommendations. The GRADE Working Group; 2013. <https://gdt.gradepro.org/app/handbook/handbook.html>
- Kirtschig G, Becker K, Günthert A, Jasaitiene D, Cooper S, Chi CC, et al. Evidence-based (S3) guideline on (anogenital) lichen sclerosis. *J Eur Acad Dermatol Venereol*. 2015;29:e1–e43.
- Green C, Guest J, Ngu W. Long-term follow-up of women with genital lichen sclerosis. *Menopause Int*. 2013;19:28–9.
- Balasubramaniam P, Lewis FM. Long-term follow-up of patients with lichen sclerosis: does it really happen? *J Obstet Gynaecol*. 2007;27:282.
- Cooper SM, Gao XH, Powell JJ, Wojnarowska F. Does treatment of vulvar lichen sclerosis influence its prognosis? *Arch Dermatol*. 2004;140:702–6.
- Powell JJ, Wojnarowska F. Lichen sclerosis. *Lancet*. 1999;353:1777–83.
- Arnold S, Fernando S, Rees S. Living with vulval lichen sclerosis: a qualitative interview study. *Br J Dermatol*. 2022;187:909–18.
- Ranum A, Pearson DR. The impact of genital lichen sclerosis and lichen planus on quality of life: a review. *Int J Womens Dermatol*. 2022;8:e042.
- Directorate-General for Research and Innovation (European Commission) et al. Scoping study on evidence to tackle high-burden under-researched medical conditions: discussion paper. Publications Office of the European Union; 2023. <https://op.europa.eu/en/publication-detail/-/publication/eae32303-96e3-11ed-b508-01aa75ed71a1/language-en/format-PDF/source-278963958>
- Neill SM, Lewis FM, Tatnall FM, Cox NH. British Association of Dermatologists' guidelines for the management of lichen sclerosis 2010. *Br J Dermatol*. 2010;163:672–82.
- Niamh L, Naveen S, Hazel B. Diagnosis of vulval inflammatory dermatoses: a pathological study with clinical correlation. *Int J Gynecol Pathol*. 2009;28:554–8.
- Kirtschig G, Cooper S. *Gynecologic dermatology: symptoms, signs and clinical management*. London: JP Medical Ltd; 2016.
- Fung MA, LeBoit PE. Light microscopic criteria for the diagnosis of early vulvar lichen sclerosis: a comparison with lichen planus. *Am J Surg Pathol*. 1998;22:473–8.
- Day T, Wilkinson E, Rowan D, Scurry J. Clinicopathologic diagnostic criteria for vulvar lichen planus. *J Low Genit Tract Dis*. 2020;24:317–29.
- Attili VR, Attili SK. Clinical and histopathological spectrum of genital lichen sclerosis in 133 cases: focus on the diagnosis of pre-sclerotic disease. *Indian J Dermatol Venereol Leprol*. 2022;88:774–80.
- Kirtschig G, Happle R. Lichen sclerosis et atrophicus of the vulva. Successful local treatment with a potent corticosteroid [Lichen sclerosis et atrophicus der Vulva. Erfolgreiche Lokalbehandlung mit einem potenten Kortikosteroid]. *Gynakologe*. 1994;27:181–2.
- Derrick EK, Ridley CM, Kobza-Black A, McKee PH, Neill SM. A clinical study of 23 cases of female anogenital carcinoma. *Br J Dermatol*. 2000;143:1217–23.
- Sahn EE, Bluestein EL, Oliva S. Familial lichen sclerosis et atrophicus in childhood. *Pediatr Dermatol*. 1994;11:160–3.
- Aslanian FM, Marques MT, Matos HJ, Pontes LFS, Porto LCS, Azevedo LMS, et al. HLA markers in familial lichen sclerosis. *J Dtsch Dermatol Ges*. 2006;4:842–7.
- Sherman V, McPherson T, Baldo M, Salim A, Gao XH, Wojnarowska F. The high rate of familial lichen sclerosis suggests a genetic contribution: an observational cohort study. *J Eur Acad Dermatol Venereol*. 2010;24:1031–4.
- Higgins CA, Cruickshank ME. A population-based case-control study of aetiological factors associated with vulval lichen sclerosis. *J Obstet Gynaecol*. 2012;32:271–5.
- Virgili A, Borghi A, Cazzaniga S, di Landro A, Naldi L, Minghetti S, et al. New insights into potential risk factors and associations in genital lichen sclerosis: data from a multicentre Italian study on 729 consecutive cases. *J Eur Acad Dermatol Venereol*. 2017;31:699–704.
- Kirtschig G, Kuik D. A Dutch cohort study confirms familial occurrence of anogenital lichen sclerosis. *J Womens Health Care*. 2014;3:209–11.
- Marren P, Yell J, Charnock FM, Bunce M, Welsh K, Wojnarowska F. The association between lichen sclerosis and antigens of the HLA system. *Br J Dermatol*. 1995;132:197–203.
- Gao XH, Barnardo MC, Winsey S, Ahmad T, Cook J, Agudelo JD, et al. The association between HLA DR, DQ antigens, and vulval lichen sclerosis in the UK: HLA DRB112 and its associated DRB112/DQB10301/04/09/010 haplotype confers susceptibility to vulval lichen sclerosis, and HLA DRB10301/04 and its associated DRB10301/04/DQB10201/02/03 haplotype protects from vulval lichen sclerosis. *J Invest Dermatol*. 2005;125:895–9.
- Azurdia RM, Luzzi GA, Byren I, Welsh K, Wojnarowska F, Marren P, et al. Lichen sclerosis in adult men: a study of HLA associations and susceptibility to autoimmune disease. *Br J Dermatol*. 1999;140:79–83.
- Khan Mohammad BP. The Immunogenetics of Morphea and lichen sclerosis. *Adv Exp Med Biol*. 2022;1367:155–72.
- Powell J, Wojnarowska F, Winsey S, Marren P, Welsh K. Lichen sclerosis premenarche: autoimmunity and immunogenetics. *Br J Dermatol*. 2000;142:481–4.
- Villa M, Dragonetti E, Grande M, Bove P, Sansalone S, Rulli F, et al. Skin phototype and local trauma in the onset of balanitis xerotica obliterans (BXO) in circumcised patients. *In Vivo*. 2012;26(1):143–6.
- Koupaie J. Letter: lichen sclerosus et atrophicus associated with Turner syndrome. *Arch Dermatol*. 1976;112:1174.
- Lagerstedt M, Karvinen K, Joki-Erkkilä M, Huotari-Orava R, Snellman E, Laasanen SL. Childhood lichen sclerosis—a challenge for clinicians. *Pediatr Dermatol*. 2013;30:444–50.
- Wegiel M, Antosz A, Gieburowska J, Szeliga K, Hankus M, Grzybowska-Chlebwoczyk U, et al. Autoimmunity predisposition

- in girls with turner syndrome. *Front Endocrinol (Lausanne)*. 2019;10:511.
33. Edmonds E, Barton G, Buisson S, Francis N, Gotch F, Game L, et al. Gene expression profiling in male genital lichen sclerosis. *Int J Exp Pathol*. 2011;92:320–5.
 34. Gambichler T, Skrygan M, Czempiel V, Tigges C, Kobus S, Meier JJ, et al. Differential expression of connective tissue growth factor and extracellular matrix proteins in lichen sclerosis. *J Eur Acad Dermatol Venereol*. 2012;26:207–12.
 35. Gambichler T, Terras S, Kreuter A, Skrygan M. Altered global methylation and hydroxymethylation status in vulvar lichen sclerosis: further support for epigenetic mechanisms. *Br J Dermatol*. 2014;170:687–93.
 36. Rotondo JC, Borghi A, Selvatici R, Magri E, Bianchini E, Montinari E, et al. Hypermethylation-induced inactivation of the IRF6 gene as a possible early event in progression of vulvar squamous cell carcinoma associated with lichen Sclerosis. *JAMA Dermatol*. 2016;152:928–33.
 37. Rotondo JC, Borghi A, Selvatici R, Mazzoni E, Bononi I, Corazza M, et al. Association of Retinoic Acid Receptor β gene with onset and progression of lichen Sclerosis-associated vulvar squamous cell carcinoma. *JAMA Dermatol*. 2018;154:819–23.
 38. Terlou A, Santegoets LA, van der Meijden WI, Heijmans-Antonissen C, Swagemakers SMA, van der Spek PJ, et al. An autoimmune phenotype in vulvar lichen sclerosis and lichen planus: a Th1 response and high levels of microRNA-155. *J Invest Dermatol*. 2012;132:658–66.
 39. Pilatz A, Altinkilic B, Schormann E, Maegel L, Izykowski N, Becker J, et al. Congenital phimosis in patients with and without lichen sclerosis: distinct expression patterns of tissue remodeling associated genes. *J Urol*. 2013;189:268–74.
 40. Kaya G, Rodriguez I, Jorcano JL, Vassalli P, Stamenkovic I. Selective suppression of CD44 in keratinocytes of mice bearing an antisense CD44 transgene driven by a tissue-specific promoter disrupts hyaluronate metabolism in the skin and impairs keratinocyte proliferation. *Genes Dev*. 1997;11:996–1007.
 41. Kaya G, Augsburg E, Stamenkovic I, Saurat JH. Decrease in epidermal CD44 expression as a potential mechanism for abnormal hyaluronate accumulation in superficial dermis in lichen sclerosis et atrophicus. *J Invest Dermatol*. 2000;115:1054–8.
 42. Farrell AM, Marren P, Dean D, Wojnarowska F. Lichen sclerosis: evidence that immunological changes occur at all levels of the skin. *Br J Dermatol*. 1999;140:1087–92.
 43. Tchorzewski H, Rotsztejn H, Banasik M, Lewkowicz P, Głowacka E. The involvement of immunoregulatory T cells in the pathogenesis of lichen sclerosis. *Med Sci Monit*. 2005;11:Cr39–r43.
 44. Corazza M, Oton-Gonzalez L, Scuderi V, Rotondo JC, Lanzillotti C, di Mauro G, et al. Tissue cytokine/chemokine profile in vulvar lichen sclerosis: an observational study on keratinocyte and fibroblast cultures. *J Dermatol Sci*. 2020;100:223–6.
 45. Zhao Y, Zhao S, Li H, Qin X, Wu X. Expression of galectin-7 in vulvar lichen sclerosis and its effect on dermal fibroblasts. *Oncol Lett*. 2018;16:2559–64.
 46. Oyama N, Chan I, Neill SM, Hamada T, South AP, Wessagowit V, et al. Autoantibodies to extracellular matrix protein 1 in lichen sclerosis. *Lancet*. 2003;362:118–23.
 47. Edmonds EV, Oyama N, Chan I, Francis N, McGrath JA, Bunker CB. Extracellular matrix protein 1 autoantibodies in male genital lichen sclerosis. *Br J Dermatol*. 2011;165:218–9.
 48. Howard A, Dean D, Cooper S, Kirtshig G, Wojnarowska F. Circulating basement membrane zone antibodies are found in lichen sclerosis of the vulva. *Australas J Dermatol*. 2004;45:12–5.
 49. Baldo M, Bhogal B, Groves RW, Powell J, Wojnarowska F. Childhood vulval lichen sclerosis: autoimmunity to the basement membrane zone protein BP180 and its relationship to autoimmunity. *Clin Exp Dermatol*. 2010;35:543–5.
 50. Baldo M, Bailey A, Bhogal B, Groves RW, Ogg G, Wojnarowska F. T cells reactive with the NC16A domain of BP180 are present in vulval lichen sclerosis and lichen planus. *J Eur Acad Dermatol Venereol*. 2010;24:186–90.
 51. Patsatsi A, Kyriakou A, Mantas A, Vavilis D, Patsialas C, Sotiriadis D. Circulating anti-BP180 NC16a and anti-BP230 autoantibodies in patients with genital lichen sclerosis do not correlate with disease activity and pruritus. *Acta Derm Venereol*. 2014;94:711–2.
 52. Sander CS, Ali I, Dean D, Thiele JJ, Wojnarowska F. Oxidative stress is implicated in the pathogenesis of lichen sclerosis. *Br J Dermatol*. 2004;151:627–35.
 53. Grassi S, Tadiotto Cicogna G, Magri F, Caterina Fortuna M, Caro G, Pernazza A, et al. Frontal fibrosing alopecia and genital lichen sclerosis: single-center experience. *J Cosmet Dermatol*. 2021;20:615–20.
 54. Harrington CI, Dunsmore IR. An investigation into the incidence of auto-immune disorders in patients with lichen sclerosis and atrophicus. *Br J Dermatol*. 1981;104:563–6.
 55. Meyrick Thomas RH, Ridley CM, McGibbon DH, Black MM. Lichen sclerosis et atrophicus and autoimmunity—a study of 350 women. *Br J Dermatol*. 1988;118:41–6.
 56. McGrath EJ, Davies MG. Lichen sclerosis arising from a chronic wound and coexistent with multiple sclerosis. *J Eur Acad Dermatol Venereol*. 2005;19:139–41.
 57. Cooper SM, Ali I, Baldo M, Wojnarowska F. The association of lichen sclerosis and erosive lichen planus of the vulva with autoimmune disease: a case-control study. *Arch Dermatol*. 2008;144:1432–5.
 58. Bjekić M, Šipetić S, Marinković J. Risk factors for genital lichen sclerosis in men. *Br J Dermatol*. 2011;164:325–9.
 59. Kreuter A, Wischniewski J, Terras S, Altmeyer P, Stücker M, Gambichler T. Coexistence of lichen sclerosis and morphea: a retrospective analysis of 472 patients with localized scleroderma from a German tertiary referral center. *J Am Acad Dermatol*. 2012;67:1157–62.
 60. Kreuter A, Kryvosheyeva Y, Terras S, Moritz R, Möllenhoff K, Altmeyer P, et al. Association of autoimmune diseases with lichen sclerosis in 532 male and female patients. *Acta Derm Venereol*. 2013;93:238–41.
 61. Lee A, Bradford J, Fischer G. Long-term management of adult vulvar lichen sclerosis: a prospective cohort study of 507 women. *JAMA Dermatol*. 2015;151:1061–7.
 62. Hu J, Hesson A, Haefner HK, Rominski S. The prevalence of self-reported medical comorbidities in patients with vulvar lichen sclerosis: a single-center retrospective study. *Int J Gynaecol Obstet*. 2021;153:340–3.
 63. Kette B, Ringel N, Bradley S, Buck E, Tefera E, Iglesia C. Prevalence of lichen sclerosis in patients with autoimmune connective tissue disorders and pelvic floor disorders: a retrospective cohort study. Proceedings of the 44th AUGS/IUGA annual meeting, Nashville, USA. *Int Urogynecol*. 2019; 307–8.
 64. Guarneri F, Giuffrida R, Di Bari F, Cannavò SP, Benvenga S. Thyroid autoimmunity and lichen. *Front Endocrinol (Lausanne)*. 2017;8:146.
 65. Simpkin S, Oakley A. Clinical review of 202 patients with vulval lichen sclerosis: a possible association with psoriasis. *Australas J Dermatol*. 2007;48:28–31.
 66. Eberz B, Berghold A, Regauer S. High prevalence of concomitant anogenital lichen sclerosis and extragenital psoriasis in adult women. *Obstet Gynecol*. 2008;111:1143–7.
 67. Becker K, Meissner V, Farwick W, Bauer R, Gaiser MR. Lichen sclerosis and atopy in boys: coincidence or correlation? *Br J Dermatol*. 2013;168:362–6.
 68. Elakis JA, Hall AP. Skin disease of penis and male genitalia is linked to atopy and circumcision: caseload in a male genital dermatology clinic. *Australas J Dermatol*. 2017;58:e68–e72.
 69. Kirk PS, Yi Y, Hadj-Moussa M, Malaeb BS. Diversity of patient profile, urethral stricture, and other disease manifestations in a cohort of adult men with lichen sclerosis. *Investig Clin Urol*. 2016;57:202–7.
 70. Hofer MD, Meeks JJ, Mehdiratna N, Granieri MA, Cashy J, Gonzalez CM. Lichen sclerosis in men is associated with elevated body mass

- index, diabetes mellitus, coronary artery disease and smoking. *World J Urol.* 2014;32:105–8.
71. Kalra S, Chawla A. Diabetes and balanoposthitis. *J Pak Med Assoc.* 2016;66:1039–41.
 72. Fan R, Leasure AC, Maisha FI, Cohen JM, Little AJ. Thyroid disorders associated with lichen sclerosis: a case-control study in the all of us research program. *Br J Dermatol.* 2022;187:797–9.
 73. Berger MB, Damico NJ, Menees SB, Fenner DE, Haefner HK. Rates of self-reported urinary, gastrointestinal, and pain comorbidities in women with vulvar lichen sclerosis. *J Low Genit Tract Dis.* 2012;16:285–9.
 74. Hieta N, Kurki S, Rintala M, Söderlund J, Hietanen S, Orte K. Association of vulvar melanoma with lichen sclerosis. *Acta Derm Venereol.* 2019;99:339–40.
 75. la Spina M, Meli MC, de Pasquale R, Perrotta RE, Lanzafame S, Caltabiano R, et al. Vulvar melanoma associated with lichen sclerosis in a child: case report and literature review. *Pediatr Dermatol.* 2016;33:e190–e194.
 76. Goldstein AT, Marinoff SC, Christopher K, Srodon M. Prevalence of vulvar lichen sclerosis in a general gynecology practice. *J Reprod Med.* 2005;50:477–80.
 77. Kirtschig G. Lichen sclerosis-presentation, diagnosis and management. *Dtsch Arztebl Int.* 2016;113:337–43.
 78. West DS, Papalas JA, Selim MA, Vollmer RT. Dermatopathology of the foreskin: an institutional experience of over 400 cases. *J Cutan Pathol.* 2013;40:11–8.
 79. Tasker GL, Wojnarowska F. Lichen sclerosis. *Clin Exp Dermatol.* 2003;28:128–33.
 80. Leibovitz A, Kaplun VV, Saposhnicov N, Habet B. Vulvovaginal examinations in elderly nursing home women residents. *Arch Gerontol Geriatr.* 2000;31:1–4.
 81. Wallace HJ. Lichen sclerosis et atrophicus. *Trans St Johns Hosp Dermatol Soc.* 1971;57:9–30.
 82. Clayton R, Stewart E, Wojnarowska F. Rising demand for the services of a dedicated dermatological vulval clinic without changes in disease profile. Proceedings of the 15th Congress of the European Academy of Dermatology and Venereology. 2006.
 83. Halonen P, Jakobsson M, Heikinheimo O, Gissler M, Pukkala E. Incidence of lichen sclerosis and subsequent causes of death: a nationwide Finnish register study. *BJOG.* 2020;127:814–9.
 84. Kizer WS, Prarie T, Morey AF. Balanitis xerotica obliterans: epidemiologic distribution in an equal access health care system. *South Med J.* 2003;96:9–11.
 85. Halonen P, Jakobsson M, Heikinheimo O, Riska A, Gissler M, Pukkala E. Lichen sclerosis and risk of cancer. *Int J Cancer.* 2017;140:1998–2002.
 86. McPherson T, Cooper S. Vulval lichen sclerosis and lichen planus. *Dermatol Ther.* 2010;23:523–32.
 87. Edmonds EV, Hunt S, Hawkins D, Dinneen M, Francis N, Bunker CB. Clinical parameters in male genital lichen sclerosis: a case series of 329 patients. *J Eur Acad Dermatol Venereol.* 2012;26:730–7.
 88. Meuli M, Briner J, Hanimann B, Sacher P. Lichen sclerosis et atrophicus causing phimosis in boys: a prospective study with 5-year followup after complete circumcision. *J Urol.* 1994;152:987–9.
 89. Becker K. Lichen sclerosis in boys. *Dtsch Arztebl Int.* 2011;108:53–8.
 90. Meffert JJ, Davis BM, Grimwood RE. Lichen sclerosis. *J Am Acad Dermatol.* 1995;32:393–416; quiz 7–8.
 91. Jensen LS, Bygum A. Childhood lichen sclerosis is a rare but important diagnosis. *Dan Med J.* 2012;59:A4424.
 92. Kyriakis KP, Emmanouelides S, Terzoudi S, Palamaras I, Damoulaki E, Evangelou G. Gender and age prevalence distributions of morphea en plaque and anogenital lichen sclerosis. *J Eur Acad Dermatol Venereol.* 2007;21:825–6.
 93. García-Bravo B, Sánchez-Pedreño P, Rodríguez-Pichardo A, Camacho F. Lichen sclerosis et atrophicus. A study of 76 cases and their relation to diabetes. *J Am Acad Dermatol.* 1988;19:482–5.
 94. Steigleder G, Schlüter M. Lichen sclerosis et atrophicus. In: Andrade R, Gumport SL, Popkin GL, Rees TD, editors. *Cancer of the skin.* Philadelphia, London, Toronto: Saunders; 1976.
 95. Krapf JM, Smith AB, Cigna ST, Goldstein AT. Presenting symptoms and diagnosis of vulvar lichen Sclerosis in premenopausal women: a cross-sectional study. *J Low Genit Tract Dis.* 2022;26:271–5.
 96. Ledwig PA, Weigand DA. Late circumcision and lichen sclerosis et atrophicus of the penis. *J Am Acad Dermatol.* 1989;20:211–4.
 97. Marren P, De Berker D, Millard P, Wojnarowska F. Bullous and haemorrhagic lichen sclerosis with scalp involvement. *Clin Exp Dermatol.* 1992;17:354–6.
 98. Madan V, Cox NH. Extensive bullous lichen sclerosis with scarring alopecia. *Clin Exp Dermatol.* 2009;34:360–2.
 99. Basak PY, Basak K. Lichen sclerosis et atrophicus of the scalp: satisfactory response to acitretin. *J Eur Acad Dermatol Venereol.* 2002;16:183–5.
 100. Schulten EA, Starink TM, van der Waal I. Lichen sclerosis et atrophicus involving the oral mucosa: report of two cases. *J Oral Pathol Med.* 1993;22:374–7.
 101. Tremaine RD, Miller RA. Lichen sclerosis et atrophicus. *Int J Dermatol.* 1989;28:10–6.
 102. Ramrakha-Jones VS, Paul M, McHenry P, Burden AD. Nail dystrophy due to lichen sclerosis? *Clin Exp Dermatol.* 2001;26:507–9.
 103. Zendell K, Edwards L. Lichen sclerosis with vaginal involvement: report of 2 cases and review of the literature. *JAMA Dermatol.* 2013;149:1199–202.
 104. Bhargava K, Lewis FM. Lichen sclerosis occurring on vaginal mucosa secondary to uterine prolapse. *J Obstet Gynaecol.* 2013;33:319–20.
 105. Shasi PB, Chapman HT, Evans DT, Jaleel H. Psychological and psychiatric morbidity in lichen sclerosis in a cohort recruited from a genitourinary medicine clinic. *Int J STD AIDS.* 2010;21:17–8.
 106. Parygina G, Slusarenko A, Smirnova I. Mental disorder in females with chronic vulvar dermatoses – the structure and risk factors. Proceedings of the 24th World congress of Dermatology, Milan. 2019.
 107. Baykal C, Kobaner GB, Copur S, Buyukbabani N. Lichen sclerosis on the sites of striae distensae and a surgical scar in a patient with coexistent morphea. *Acta Dermatovenereol Croat.* 2019;27:44–6.
 108. Warrington SA, de San Lázaro C. Lichen sclerosis et atrophicus and sexual abuse. *Arch Dis Child.* 1996;75:512–6.
 109. Powell J, Wojnarowska F. Childhood vulval lichen sclerosis and sexual abuse are not mutually exclusive diagnoses. *BMJ.* 2000;320:311.
 110. Sideri M, Parazzini F, Rognoni MT, la Vecchia C, Negri E, Garsia S, et al. Risk factors for vulvar lichen sclerosis. *Am J Obstet Gynecol.* 1989;161:38–42.
 111. Tang GX, Wu X, Chen JP, Zhou BS. Study on the risk factors of 100 cases with vulvar dystrophy. *Zhonghua Liu Xing Bing Xue Za Zhi = Zhonghua Liuxingbingxue Zazhi [Chinese].* 2003;24(10):932–4.
 112. Edwards LR, Privette ED, Patterson JW, Tchernev G, Chokoeva AA, Wollina U, et al. Radiation-induced lichen sclerosis of the vulva: first report in the medical literature. *Wien Med Wochenschr.* 2017;167:74–7.
 113. Moftah N. Radiotherapy related dermatoses. *Journal of the Dermatology Nurses' Association Conference: 24th World Congress of Dermatology Milan Italy.* 2020;12:85–8.
 114. Gupta S, Malhotra AK, Ajith C. Lichen sclerosis: role of occlusion of the genital skin in the pathogenesis. *Indian J Dermatol Venereol Leprol.* 2010;76:56–8.
 115. Owen CM, Yell JA. Genital lichen sclerosis associated with incontinence. *J Obstet Gynaecol.* 2002;22:209–10.
 116. Edmonds EV, Bunker CB. Nuclear magnetic resonance spectroscopy of urine in male genital lichen sclerosis. *Br J Dermatol.* 2010;163:1355–6.
 117. Bunker CB. Occlusion, urine and genital lichen sclerosis. *Indian J Dermatol Venereol Leprol.* 2012;78:367–8.
 118. Bratila E, Cirstoiu M, Mehedintu C, Berceanu C, Bohiltea R, Toader O, et al. The effect of chronic vulvar dystrophy on urinary continence in patients at climacterium. *Maturitas.* 2017;100:169.

119. Kravvas G, Muneer A, Watchorn R, Castiglione F, Haider A, Freeman A, et al. Male genital lichen sclerosus, micro incontinence and occlusion: mapping the disease across the prepuce. *Clin Exp Dermatol.* 2022;12:12.
120. Panou E, Panagou E, Foley C, Kravvas G, Watchorn R, Alnajjar H, et al. Male genital lichen sclerosus associated with urological interventions and microincontinence: a case series of 21 patients. *Clin Exp Dermatol.* 2022;47:107–9.
121. Becker K. Atopy, the barrier, urine and genital lichen sclerosus: reply from the authors. *Br J Dermatol.* 2013;169:953–4.
122. Eisendle K, Grabner T, Kutzner H, Zelger B. Possible role of *Borrelia burgdorferi* sensu lato infection in lichen sclerosus. *Arch Dermatol.* 2008;144:591–8.
123. Aberer E, Surtov-Pudar M, Wilfinger D, Deutsch A, Leitinger G, Schaidler H. Co-culture of human fibroblasts and *Borrelia burgdorferi* enhances collagen and growth factor mRNA. *Arch Dermatol Res.* 2018;310:117–26.
124. Vasudevan B, Sagar A, Bahal A, Mohanty AP. Extragenital lichen sclerosus with aetiological link to *Borrelia*. *Med J Armed Forces India.* 2011;67:370–3.
125. Shelley WB, Shelley ED, Amurao CV. Treatment of lichen sclerosus with antibiotics. *Int J Dermatol.* 2006;45:1104–6.
126. Zollinger T, Mertz KD, Schmid M, Schmitt A, Pfaltz M, Kempf W. *Borrelia* in granuloma annulare, morphea and lichen sclerosus: a PCR-based study and review of the literature. *J Cutan Pathol.* 2010;37:571–7.
127. Ozkan S, Atabay N, Fetil E, Erkizan V, Gunes AT. Evidence for *Borrelia burgdorferi* in morphea and lichen sclerosus. *Int J Dermatol.* 2000;39:278–83.
128. Fujiwara H, Fujiwara K, Hashimoto K, Mehregan AH, Schaumburg-Lever G, Lange R, et al. Detection of *Borrelia burgdorferi* DNA (*B garinii* or *B afzelii*) in morphea and lichen sclerosus et atrophicus tissues of German and Japanese but not of US patients. *Arch Dermatol.* 1997;133:41–4.
129. Afa G, Caprilli F, Crescimbeni E, Morrone A, Prignano G, Fazio M. Anti-*Borrelia burgdorferi* antibodies in chronic erythema migrans, benign lymphadenosis cutis, scleroderma and scleroatrophic lichen [Anticorpi anti-*Borrelia burgdorferi* nell'eritema cronico migrante, nella lymphadenosis cutis benigna, nella sclerodermia e nel lichen scleroatifico]. *G Ital Dermatol Venereol.* 1990;125:369–73.
130. Alonso-Llamazares J, Persing DH, Anda P, Gibson LE, Rutledge BJ, Iglesias L. No evidence for *Borrelia burgdorferi* infection in lesions of morphea and lichen sclerosus et atrophicus in Spain. A prospective study and literature review. *Acta Derm Venereol.* 1997;77:299–304.
131. Schempp C, Bocklage H, Lange R, Kolmel HW, Orfanos CE, Gollnick H. Further evidence for *Borrelia burgdorferi* infection in morphea and lichen sclerosus et atrophicus confirmed by DNA amplification. *J Invest Dermatol.* 1993;100:717–20.
132. Müller KE. Damage of collagen and elastic fibres by *borrelia burgdorferi* – known and new clinical and histopathological aspects. *Open Neurol J.* 2012;6:179–86.
133. DeVito JR, Merogi AJ, Vo T, Boh EE, Fung HK, Freeman SM, et al. Role of *Borrelia burgdorferi* in the pathogenesis of morphea/scleroderma and lichen sclerosus et atrophicus: a PCR study of thirty-five cases. *J Cutan Pathol.* 1996;23:350–8.
134. Colomé-Grimmer MI, Payne DA, Tying SK, Sánchez RL. *Borrelia burgdorferi* DNA and *Borrelia hermsii* DNA are not associated with morphea or lichen sclerosus et atrophicus in the southwestern United States. *Arch Dermatol.* 1997;133:1174.
135. Vasudevan B, Chatterjee M. Lyme borreliosis and skin. *Indian J Dermatol.* 2013;58:167–74.
136. Aberer E, Schmidt BL, Breier F, Kinaciyan T, Luger A. Amplification of DNA of *Borrelia burgdorferi* in urine samples of patients with granuloma annulare and lichen sclerosus et atrophicus [3]. *Arch Dermatol.* 1999;135(2):210–2.
137. Aberer E, Kollegger H, Kristoferitsch W, Stanek G. Neuroborreliosis in morphea and lichen sclerosus et atrophicus. *J Am Acad Dermatol.* 1988;19:820–5.
138. Menni S, Pistrutto G, Gianni E. Infantile sclero-atrophic lichen and infection caused by *Borrelia burgdorferi* [Lichen sclero-atifico infantile e infezione da *Borrelia burgdorferi*]. *G Ital Dermatol Venereol.* 1989;124:267–9.
139. Svecova D, Buchvald J. *Borrelia burgdorferi* antibodies in scleroderma circumscripta, lichen sclerosus et atrophicus, erythema nodosum, granuloma annulare, erythema annulare and chronic urticaria [Protilátky proti *Borrelia burgdorferi* pri sclerodermia circumscripta, lichen sclerosus et atrophicus, erythema nodosum, granuloma anulare, erythema anulare a urticaria chronica]. *Bratisl Lek Listy.* 2000;101:194–9.
140. George AA, Hixson CD, Peckham SJ, Tyler D, Zelger B. A case of oral lichen sclerosus with gingival involvement and *Borrelia* identification. *Histopathology.* 2014;65:146–8.
141. Fesler MC, Middelveen MJ, Burke JM, Stricker RB. Erosive vulvovaginitis associated with *Borrelia burgdorferi* infection. *J Investig Med High Impact Case Rep.* 2019;7:2324709619842901.
142. Vaccaro M, Guarneri F, Borgia F, Cannavò SP, Benvenega S. Association of lichen sclerosus and autoimmune thyroiditis: possible role of *Borrelia burgdorferi*? *Thyroid.* 2002;12:1147–8.
143. Ross SA, Sanchez JL, Taboas JO. Spirochetal forms in the dermal lesions of morphea and lichen sclerosus et atrophicus. *Am J Dermatopathol.* 1990;12:357–62.
144. Breier F, Khanakah G, Stanek G, Kunz G, Aberer E, Schmidt B, et al. Isolation and polymerase chain reaction typing of *Borrelia afzelii* from a skin lesion in a seronegative patient with generalized ulcerating bullous lichen sclerosus et atrophicus. *Br J Dermatol.* 2001;144:387–92.
145. Edmonds E, Mavin S, Francis N, Ho-Yen D, Bunker C. *Borrelia burgdorferi* is not associated with genital lichen sclerosus in men. *Br J Dermatol.* 2009;160:459–60.
146. Aberer E, Stanek G. Histological evidence for spirochetal origin of morphea and lichen sclerosus et atrophicus. *Am J Dermatopathol.* 1987;9:374–9.
147. Pinazo Canales I, Betloch Mas I, Mestre Bauza F, Salva Armengod F, Parras Vázquez F, Alomar CJ. Determination of antibodies against *Borrelia burgdorferi* in patients with morphea, lichen sclerosus et atrophicus and erythema chronicum migrans [Determinación de anticuerpos frente a *Borrelia burgdorferi* en pacientes con morfea, liquen escleroso y atrófico y eritema crónico migrans]. *Rev Clin Esp.* 1990;186:320–3.
148. Dillon WI, Saed GM, Fivenson DP. *Borrelia burgdorferi* DNA is undetectable by polymerase chain reaction in skin lesions of morphea, scleroderma, or lichen sclerosus et atrophicus of patients from North America. *J Am Acad Dermatol.* 1995;33:617–20.
149. Tuffanelli D. Do some patients with morphea and lichen sclerosus et atrophicus have a *Borrelia* infection? *Am J Dermatopathol.* 1987;9(5):371–3.
150. Aberer E, Neumann R, Lubec G. Acrodermatitis chronica atrophicans in association with lichen sclerosus et atrophicans: tubulo-interstitial nephritis and urinary excretion of spirochete-like organisms. *Acta Derm Venereol.* 1987;67:62–5.
151. Kaya G, Berset M, Prins C, Chavaz P, Saurat JH. Chronic borreliosis presenting with morphea- and lichen sclerosus et atrophicus-like cutaneous lesions. A case report. *Dermatology.* 2001;202:373–5.
152. Buechner SA, Winkelmann RK, Lautenschlager S, Gilli L, Rufli T. Localized scleroderma associated with *Borrelia burgdorferi* infection. Clinical, histologic, and immunohistochemical observations. *J Am Acad Dermatol.* 1993;29:190–6.
153. Asbrink E. Erythema chronicum migrans Afzelius and acrodermatitis chronica atrophicans. Early and late manifestations of Ixodes ricinus-borne *Borrelia* spirochetes. *Acta Derm Venereol Suppl (Stockh).* 1985;118:1–63.
154. Katinka P, Dora P, Antal B, Merksz M, Attila K, Mazán M, et al. In situ mycoplasma infection as aetiological factor in genital lichen sclerosus. *J Invest Dermatol.* 2010;2:S14.
155. Ponyai K, Bognar P, Pinter D, Mazan M, Szathmary Z, Ostorhazy E, et al. Mycoplasma infection – a possible etiological cofactor in

- morphoea and lichen sclerosus et atrophicus. *J Invest Dermatol.* 2009;2:S102.
156. Nasca MR, Lacarrubba F, Micali G. Human papillomavirus infection and lichen sclerosus: coincidence or link? *Int J Dermatol.* 2018;57:617–8.
 157. Shim TN, Harwood CA, Marsh SG, Gotch FM, Quint W, de Koning MN, et al. Immunogenetics and human papillomavirus (HPV) in male genital lichen sclerosus (MGLSc). *Int J STD AIDS.* 2020;31:1334–9.
 158. Pilatz A, Altinkilic B, Ruzs A, Izykowski N, Traenkenschuh W, Rische J, et al. Role of human papillomaviruses in persistent and glucocorticoid-resistant juvenile phimosis. *J Eur Acad Dermatol Venereol.* 2013;27:716–21.
 159. Huang HJ, Murakami T, Yamabe T. Papillomavirus infection of the vulva. *Nippon Sanka Fujinka Gakkai Zasshi – Acta Obstetrica et Gynaecologica Japonica.* 1987;39:959–64.
 160. Aide S, Lattario FR, Almeida G, do Val IC, da Costa Carvalho M. Epstein-Barr virus and human papillomavirus infection in vulvar lichen sclerosus. *J Low Genit Tract Dis.* 2010;14:319–22.
 161. Lacour J, Nicot T, Bedane C, Ortonne JP, Bonnetblanc JM. Bullous lichen sclerosus with chronic hepatitis C virus infection [7]. *Br J Dermatol.* 1997;137(3):474–6.
 162. Basile S, Pinelli S, Benedetti Panici P, Angioli R, Plotti F, Giannarelli D, et al. Association between helicobacter pylori infection and vulvar lichen sclerosus: a clinical comparative study. *Eur J Dermatol.* 2018;28:226–7.
 163. Brunner A, Medvezc M, Makra N, Sárdy M, Komka K, Gugolya M, et al. Human beta defensin levels and vaginal microbiome composition in post-menopausal women diagnosed with lichen sclerosus. *Sci Rep.* 2021;11:15999.
 164. Cohen AJ, Gaither TW, Srirangapatanam S, Castellanos ER, Enriquez A, Fergus KB, et al. Synchronous genitourinary lichen sclerosus signals a distinct urinary microbiome profile in men with urethral stricture disease. *World J Urol.* 2021;39:605–11.
 165. Watchorn RE, van den Munkhof EHA, Quint KD, Eliahoo J, de Koning MNC, Quint WGV, et al. Balanopreputial sac and urine microbiota in patients with male genital lichen sclerosus. *Int J Dermatol.* 2021;60:201–7.
 166. Chattopadhyay M, Sterling J. Skin diseases affecting the vulva. *Obstet Gynaecol Reprod Med.* 2011;21(6):169–75.
 167. Liu X, Zhuo Y, Zhou Y, Hu J, Wen H, Xiao C. Analysis of the vulvar skin microbiota in asymptomatic women and patients with vulvar lichen sclerosus based on 16S rRNA sequencing. *Front Cell Dev Biol.* 2022;10:842031.
 168. Vieira-Baptista P, Cavaco-Gomes J, Lima-Silva J, Beires J, Martinez-de-Oliveira J. What differentiates symptomatic from asymptomatic women with vulvar lichen sclerosus? *J Low Genit Tract Dis.* 2013;2:S113.
 169. Grasso F, Grasso V. Anxiety as risk factor for vulvar lichen sclerosus et atrophicus. *Gazzetta Medica Italiana Archivio per le Scienze Mediche.* 2014;173(5):317–9.
 170. Wong YW, Powell J, Oxon MA. Lichen sclerosus. A review. *Minerva Med.* 2002;93:95–9.
 171. Iannaccone AM, Verrusio G, Iurassich S. Female lichen sclerosus genitalis: discomfort and adaptation. *Clin Ter.* 2016;167:113–20.
 172. Günthert AR, Faber M, Knappe G, Hellriegel S, Emons G. Early onset vulvar lichen Sclerosus in premenopausal women and oral contraceptives. *Eur J Obstet Gynecol Reprod Biol.* 2008;137:56–60.
 173. Amri M, Zili J, Belhadjmohamed W, et al. Lichen sclerosus – Monomelic scleroderma association in a diabetic patient. [French]. Association lichen sclereux-sclerodermie monomelique chez une diabetique. *Nouvelles Dermatologiques.* 2001;20(6):375–8.
 174. Mirastschijski U, Schwenke C, Melchior S, Cediti C. Buried penis: a comprehensive review on Aetiology, classification and plastic-surgical reconstruction [Buried Penis: Aktuelle Übersicht über Aetiologie, Klassifikation und plastisch-chirurgische Rekonstruktion]. *Handchir Mikrochir Plast Chir.* 2017;49:78–84.
 175. Doiron PR, Bunker CB. Obesity-related male genital lichen sclerosus. *J Eur Acad Dermatol Venereol.* 2017;31:876–9.
 176. Anandan L, Mohammed A. Surgical management of buried penis in adults. *Cent European J Urol.* 2018;71(3):346–52.
 177. Cocco A, Cito G, Falcone M, Capece M, di Maida F, Morelli G, et al. Subjective and objective results in surgical correction of adult acquired buried penis: a single-centre observational study. *Arch Ital Urol Androl.* 2019;91:25–9.
 178. Falcone M, Capogrosso P, Sokolakis I, Dimitropoulos K, Minhas S, Salonia A, et al. What are the benefits and harms of the surgical management options for adult buried penis? A systematic review. *Eur Urol.* 2022;81(Supplement 1):S1569.
 179. Alharbi A, Khobrani A, Noor A, Alghamdi W, Alotaibi A, Alnuhait M, et al. Risk of lichen Sclerosus and lichen planus in patients receiving immune checkpoint inhibitors. *Int J Environ Res Public Health.* 2022;20:580.
 180. Fahy CMR, Torgerson RR, Davis MDP. Final diagnosis of 112 girls presenting with genital Mucocutaneous symptoms and signs: the Mayo Clinic experience. *Pediatr Dermatol.* 2017;34:e279–e280.
 181. Raj G, Bell HK. A multi-centre audit on genital lichen sclerosus in the north West of England. *J Eur Acad Dermatol Venereol.* 2014;28:963–6.
 182. van der Meijden WI, Boffa MJ, ter Harmsel B, Kirtschig G, Lewis F, Moyal-Barracco M, et al. 2021 European guideline for the management of vulval conditions. *J Eur Acad Dermatol Venereol.* 2022;36:952–72.
 183. Sauder MB, Linzon-Smith J, Beecker J. Extragenital bullous lichen sclerosus. *J Am Acad Dermatol.* 2014;71:981–4.
 184. Uitto J, Santa Cruz DJ, Bauer EA, Eisen AZ. Morphea and lichen sclerosus et atrophicus. Clinical and histopathologic studies in patients with combined features. *J Am Acad Dermatol.* 1980;3:271–9.
 185. Shiver M, Papasakelariou C, Brown JA, Wirges M, Kincannon J. Extragenital bullous lichen sclerosus in a pediatric patient: a case report and literature review. *Pediatr Dermatol.* 2014;31:383–5.
 186. Kreuter A, Gambichler T, Avermaete A, Happe M, Bacharach-Buhles M, Hoffmann K, et al. Low-dose ultraviolet A1 phototherapy for extragenital lichen sclerosus: results of a preliminary study. *J Am Acad Dermatol.* 2002;46:251–5.
 187. Shah CT, Mandell JW, Kirzhner M. Lichen sclerosus of the eyelid. *Cutis.* 2020;106:E16–E17.
 188. Kawakami Y, Oyama N, Hanami Y, Kimura T, Kishimoto K, Yamamoto T. A case of lichen sclerosus of the scalp associated with autoantibodies to extracellular matrix protein 1. *Arch Dermatol.* 2009;145:1458–60.
 189. Mercieca L, Collier NJ, Motta L, Singh M. A linear hypopigmented lesion on the forehead. *Clin Exp Dermatol.* 2019;44:664–6.
 190. Kreuter A, Tigges C, Gaifullina R, Kirschke J, Altmeyer P, Gambichler T. Pulsed high-dose corticosteroids combined with low-dose methotrexate treatment in patients with refractory generalized extragenital lichen sclerosus. *Arch Dermatol.* 2009;145:1303–8.
 191. Uthayakumar AK, Kravvas G, Bunker CB. Extragenital lichen sclerosus arising in tattooed skin. *BMJ Case Rep.* 2022;15:e246216.
 192. Glaser KS, Glaser EN, Piliang M, Anthony J. Extragenital lichen sclerosus et atrophicus within a skin graft scar. *JAAD Case Rep.* 2018;4:938–40.
 193. van Cranenburgh OD, Nijland SBW, Lindeboom R, de Korte J, de Rie MA, ter Stege JA, et al. Patients with lichen sclerosus experience moderate satisfaction with treatment and impairment of quality of life: results of a cross-sectional study. *Br J Dermatol.* 2017;176:1508–15.
 194. Van De Nieuwenhof HP, Meeuwis KA, Nieboer TE, Vergeer MC, Massuger LF, De Hullu JA. The effect of vulvar lichen sclerosus on quality of life and sexual functioning. *J Psychosom Obstet Gynaecol.* 2010;31:279–84.
 195. Vittrup G, Mørup L, Heilesen T, Jensen D, Westmark S, Melgaard D. Quality of life and sexuality in women with lichen sclerosus: a cross-sectional study. *Clin Exp Dermatol.* 2022;47:343–50.
 196. Poindexter G, Morrell DS. Anogenital pruritus: lichen sclerosus in children. *Pediatr Ann.* 2007;36:785–91.

197. Schlosser BJ, Mirowski GW. Lichen sclerosus and lichen planus in women and girls. *Clin Obstet Gynecol*. 2015;58:125–42.
198. van der Avoort IA, Tiemes DE, van Rossum MM, van der Vleuten CJ, Massuger LF, de Hullu JA. Lichen sclerosus: treatment and follow-up at the departments of gynaecology and dermatology. *J Low Genit Tract Dis*. 2010;14:118–23.
199. Yesudian PD, Sugunendran H, Bates CM, O'Mahony C. Lichen sclerosus. *Int J STD AIDS*. 2005;16:465–73, test 74.
200. Ventegodt S. The holistic vulva clinic: an integrative approach to the treatment of genital, sexual and non-sexual pain and the other health problems related to the female gender. *J Pain Manage*. 2010;3:217–32.
201. Simpson RC, Cooper SM, Kirtschig G, Larsen S, Lawton S, McPhee M, et al. Future research priorities for lichen sclerosus – results of a James Lind Alliance priority setting partnership. *Br J Dermatol*. 2019;180:1236–7.
202. Tran DA, Tan X, Macri CJ, Goldstein AT, Fu SW. Lichen sclerosus: an autoimmunopathogenic and genomic enigma with emerging genetic and immune targets. *Int J Biol Sci*. 2019;15:1429–39.
203. Corazza M, Schettini N, Zedde P, Borghi A. Vulvar lichen sclerosus from pathophysiology to therapeutic approaches: evidence and prospects. *Biomedicine*. 2021;9:950.
204. Bocheńska K, Smolińska E, Moskot M, Jakóbkiewicz-Banecka J, Gabig-Cimińska M. Models in the research process of psoriasis. *Int J Mol Sci*. 2017;18:2514.
205. Kim D, Kobayashi T, Nagao K. Research techniques made simple: mouse models of atopic dermatitis. *J Invest Dermatol*. 2019;139:984–990.e1.
206. Chattopadhyay S, Arnold JD, Malayil L, Hittle L, Mongodin EF, Marathe KS, et al. Potential role of the skin and gut microbiota in premenarchal vulvar lichen sclerosus: a pilot case-control study. *PLoS One*. 2021;16:e0245243.
207. Virgili A, Borghi A, Cazzaniga S, di Landro A, Naldi L, Minghetti S, et al. Gender differences in genital lichen sclerosus: data from a multicenter Italian study on 729 consecutive cases. *G Ital Dermatol Venereol*. 2020;155:155–60.
208. Kumar KS, Morrel B, van Hees CLM, van der Toorn F, van Dorp W, Mendels EJ. Comparison of lichen sclerosus in boys and girls: a systematic literature review of epidemiology, symptoms, genetic background, risk factors, treatment, and prognosis. *Pediatr Dermatol*. 2022;39:400–8.
209. Carlson BC, Hofer MD, Ballek N, Yang XJ, Meeks JJ, Gonzalez CM. Protein markers of malignant potential in penile and vulvar lichen sclerosus. *J Urol*. 2013;190:399–406.
210. Paolino G, Panetta C, Cota C, Muscardin L, Donati P, Di Carlo A. Lichen sclerosus and the risk of malignant progression: a case series of 159 patients. *G Ital Dermatol Venereol*. 2013;148:673–8.
211. Potapov AL, Sirotkina MA, Matveev LA, Dudenkova VV, Elagin VV, Kuznetsov SS, et al. Multiphoton microscopy assessment of the structure and variability changes of dermal connective tissue in vulvar lichen sclerosus: a pilot study. *J Biophotonics*. 2022;15:e202200036.
212. Tedesco M, Bellei B, Garelli V, Caputo S, Latini A, Giuliani M, et al. Adipose tissue stromal vascular fraction and adipose tissue stromal vascular fraction plus platelet-rich plasma grafting: new regenerative perspectives in genital lichen sclerosus. *Dermatol Ther*. 2020;33:e14277.
213. Zucchi A, Cai T, Cavallini G, D'Achille G, Pastore AL, Franco G, et al. Genital lichen sclerosus in male patients: a new treatment with polydeoxyribonucleotide. *Urol Int*. 2016;97:98–103.
214. Villalpando BK, Wyles SP, Schaefer LA, Bodiford KJ, Bruce AJ. Platelet-rich plasma for the treatment of lichen sclerosus. *Plast Aesthet Res*. 2021;8:63.
215. Tedesco M, Garelli V, Elia F, Sperati F, Morrone A, Migliano E. Efficacy of injecting hybrid cooperative complexes of hyaluronic acid for the treatment of vulvar lichen sclerosus: a preliminary study. *J Cosmet Dermatol*. 2022;35:e15338.
216. Bernhardt T, Semmler ML, Schäfer M, Bekeschus S, Emmert S, Boeckmann L. Plasma medicine: applications of cold atmospheric pressure plasma in dermatology. *Oxidative Med Cell Longev*. 2019;2019:3873928.
217. Polat G, Erni B, Navarini A, Kind A, Mueller SM. Three patients with chronic vulvar pruritus successfully treated with cold atmospheric pressure plasma. *J Dtsch Dermatol Ges*. 2021;19:1346–9.
218. Simpson RC, Kirtschig G, Selk A, von Seitzberg S, Vittrup G, Bissonnette I, et al. Core outcome domains for lichen sclerosus: a CORALS initiative consensus statement. *Br J Dermatol*. 2023;188:628–35.
219. Erni B, Navarini AA, Huang D, Schoetzau A, Kind A, Mueller SM. Proposition of a severity scale for lichen sclerosus: the “clinical lichen Sclerosus score”. *Dermatol Ther*. 2021;34:e14773.

SUPPORTING INFORMATION

Additional supporting information can be found online in the Supporting Information section at the end of this article.

How to cite this article: Kirtschig G, Kinberger M, Kreuter A, Simpson R, Günthert A, van Hees C, et al. EuroGuiderm guideline on lichen sclerosus—introduction into lichen sclerosus. *J Eur Acad Dermatol Venereol*. 2024;00:1–24. <https://doi.org/10.1111/jdv.20082>